ARCH SOC ESP OFTALMOL. 2022; **XXX(XX)**: XXX-XXX

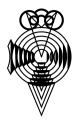

ARCHIVOS DE LA SOCIEDAD ESPAÑOLA DE OFTALMOLOGÍA



www.elsevier.es/oftalmologia

### **Original article**

# Guidance on brolucizumab management recommendations $\stackrel{\scriptscriptstyle \,\wedge}{}$

## A. Fonollosa<sup>*a,b*</sup>, R. Gallego-Pinazo<sup>*c*</sup>, L. Sararols<sup>*d,e*</sup>, A. Adán<sup>*f,g*</sup>, M. López-Gálvez<sup>*h,i,k,\**</sup>, M.S. Figueroa<sup>*j,k*</sup>

<sup>a</sup> Servicio de Oftalmología, Hospital Universitario de Cruces, Barakaldo, Vizcaya, Spain

<sup>b</sup> Instituto Oftalmológico Bilbao, Bilbao, Spain

<sup>c</sup> Unidad de Mácula y Ensayos Clínicos, Clínica Oftalvist, Valencia, Spain

<sup>d</sup> Servicio de Oftalmología, Hospital General de Granollers, Granollers, Barcelona, Spain

<sup>e</sup> Servicio de Oftalmología, Hospital Universitario General de Cataluña, Sant Cugat del Vallès, Barcelona, Spain

<sup>f</sup> Institut Clínic d'Oftalmologia (ICOF), Hospital Clínic, Barcelona, Spain

<sup>g</sup> Instituto de Investigaciones Biomédicas August Pi i Sunyer (IDIBAPS), Barcelona, Spain

<sup>h</sup> Servicio de Oftalmología, Hospital Clínico Universitario de Valladolid, Valladolid, Spain

<sup>i</sup> Instituto de Oftalmobiología Aplicada (IOBA), Universidad de Valladolid, Valladolid, Spain

<sup>j</sup> Unidad de Retina, Clínica Baviera, Madrid, Spain

<sup>k</sup> Servicio de Oftalmología, Hospital Universitario Ramón y Cajal, Madrid, Spain

#### ARTICLE INFO

Article history: Received 2 December 2021 Accepted 21 February 2022 Available online xxx

Keywords: Brolucizumab Wet AMD Patient management Anti-VEGF Intraocular inflammation Retinal vasculitis

#### ABSTRACT

Purpose: Brolucizumab, a new generation anti-VEGF, has demonstrated efficacy and safety in AMD in the pivotal HAWK and HARRIER trials. Post-marketing, previously undetected adverse events related to intraocular inflammation have been reported. An independent post hoc review of the pivotal trials puts the rate of IOI at 4.6%. The aim of this paper is to propose a set of recommendations for implementing the management of brolucizumab in clinical practice.

*Methods:* The recommendations made by the authors are based on their clinical experience, critical review of (i) the pivotal trials, the post-hoc analysis of the Safety Review Committee, (ii), and (iii) the published literature.

*Results*: In the pivotal trials, brolucizumab showed sustained functional gains, superior anatomical outcomes with potentially longer intervals between injections and a welltolerated overall safety profile. Adverse events reported post-marketing include retinal vasculitis and retinal vascular occlusion. Based on the available information, experts recommend (i) ruling out non-recommended patient profiles (prior history of ORI), (ii) screening the patient prior to each injection to rule out active ORI, (iii) monitoring the patient for early warning signs, and (iv) treating immediately should any adverse events develop.

\* Corresponding author.

<sup>\*</sup> Please cite this article as: Fonollosa A, Gallego-Pinazo R, Sararols L, Adán A, López-Gálvez M, Figueroa MS. Guía de recomendaciones para el manejo de brolucizumab. Arch Soc Esp Oftalmol. 2022. https://doi.org/10.1016/j.oftal.2022.02.006

E-mail address: maribel@ioba.med.uva.es (M. López-Gálvez).

<sup>2173-5794/© 2022</sup> The Author(s). Published by Elsevier España, S.L.U. on behalf of Sociedad Española de Oftalmología. This is an open access article under the CC BY license (http://creativecommons.org/licenses/by/4.0/).

ARCH SOC ESP OFTALMOL. 2022; **x x x(x x)**: XXX-XXX

Conclusions: The adverse events reported are rare, but may be associated with severe and irreversible loss of visual acuity. The recommendations made are intended to facilitate the management of brolucizumab in the routine practice of retinologists, to ensure patient safety and, should any adverse events occur, to minimise their impact on vision.

© 2022 The Author(s). Published by Elsevier España, S.L.U. on behalf of Sociedad Española de Oftalmología. This is an open access article under the CC BY license (http:// creativecommons.org/licenses/by/4.0/).

#### Guía de recomendaciones para el manejo de brolucizumab

#### RESUMEN

*Objetivo*: Brolucizumab, un anti-VEGF de nueva generación, ha demostrado su eficacia y seguridad en degeneración macular asociada a la edad neovascular exudativa (DMAEn) en los ensayos pivotales HAWK y HARRIER. Tras su comercialización, se han reportado eventos adversos relacionados con la inflamación intraocular no detectados previamente. Una revision *post hoc* independiente de los ensayos pivotales cifra la tasa de IIO en 4,6%. El objetivo de este trabajo es proponer una serie de recomendaciones para implementar el manejo de brolucizumab en la práctica clínica.

Método: Las recomendaciones realizadas por los autores se han basado en su experiencia clínica y la revisión crítica de: 1) los ensayos pivotales; 2) el análisis post hoc del Comité de Revisión de Seguridad, y 3) la literatura publicada.

Resultados: En los ensayos pivotales, brolucizumab mostró ganancias funcionales sostenidas, resultados anatómicos superiores con intervalos entre inyecciones potencialmente más prolongados y un perfil de seguridad global bien tolerado. Los eventos adversos reportados tras la comercialización incluyen vasculitis retiniana y la oclusión vascular retiniana. De acuerdo con la información disponible, los expertos recomiendan 1) descartar los perfiles de pacientes no recomendados (historial previo de IIO), 2) explorar al paciente antes de cada inyección para descartar la presencia de IIO activa, 3) monitorizar al paciente para detectar precozmente los signos de alerta, y 4) tratar de inmediato en el caso de que se desarrolle algún evento adverso.

Conclusiones: Los eventos adversos reportados son poco frecuentes, pero pueden estar asociados con una pérdida severa e irreversible de agudeza visual. Las recomendaciones realizadas pretenden facilitar el manejo de brolucizumab en la práctica habitual de los retinólogos, garantizar la seguridad del paciente y, en caso de que se produzca alguno de los eventos adversos, minimizar su impacto sobre la visión.

© 2022 El Autor(s). Publicado por Elsevier España, S.L.U. en nombre de Sociedad Española de Oftalmología. Este es un artículo Open Access bajo la licencia CC BY (http:// creativecommons.org/licenses/by/4.0/).

Introduction

The development of anti-VEGF (vascular endothelial growth factor) therapy was a paradigm shift in the treatment of exudative neovascular age-related macular degeneration (ENAMD).<sup>1,2</sup> Since its introduction in 2006, the incidence of blindness among AMD patients with ENAMD has been reduced by more than 50%.<sup>3-6</sup> However, there are still significant unmet needs in the management of ENAMD. Currently, evidence from real clinical practice in Spain with ENAMD patients shows that almost 70% of the intervals between specialist visits and almost 50% of the intervals between injections are no longer than 8 weeks after 2 years of follow-up.<sup>7</sup> This places a high burden of disease on clinicians, patients and caregivers,<sup>8</sup> potentially impacting on the appropriate followup and treatment of patients, and leading many to a situation of undertreatment with suboptimal visual acuity gains.<sup>9</sup> Furthermore, although the presence of retinal fluid is considered

a criterion for retreatment by the main scientific societies.<sup>10–13</sup> evidence from actual clinical practice shows that more than 50% of AMD patients' eyes have persistent fluid after 2 years of follow-up<sup>14</sup> and 35% still have persistent fluid after a decade of treatment.<sup>15</sup>

Brolucizumab is a single-chain antibody that was developed with the aim of exerting a more potent and longer-lasting effect on macular neovascularisation to reduce the periodicity of injections and thereby reduce the burden of disease.<sup>16</sup> The efficacy of brolucizumab was demonstrated in its pivotal HAWK and HARRIER trials, the most recent and robust clinical evidence for the drug in AMD. Brolucizumab 6 mg showed non-inferiority in visual acuity gain to aflibercept at week 48 (primary endpoint), a gain that was maintained over time until week 96. At week 16, after the loading phase (same number of injections for both drugs), the brolucizumab arm showed a lower percentage of patients with presence of disease activity. Brolucizumab 6 mg was superior to aflibercept in terms of retinal anatomical improvement at weeks 16 and 48,

Palabras clave: Brolucizumab DMAE húmeda Manejo del paciente Anti-VEGF Inflamación intraocular Vasculitis retiniana

#### ARCH SOC ESP OFTALMOL. 2022; xxx(xx): XXX-XXX

with results maintained until week 96: reduction of central retinal thickness (CRT) and resolution of intraretinal fluid (IRF)/subretinal fluid (SRF) and below retinal pigment epithelium (sub-RPE). These results were obtained with more than 50% of patients treated with brolucizumab at an interval every 12 weeks immediately after the loading phase until the first year. More than 75% of these patients were maintained at a 12 weekly interval until the end of the study.<sup>17,18</sup>

Brolucizumab 6 mg showed a higher rate of intraocular inflammation (IOI) than aflibercept 2 mg (4.5% vs. 0.9%). More than 90% of IOI cases were mild or moderate and 85.3% resolved without sequelae. Retinal arterial occlusion (RAO) events had a rate of 0.9%. However, the proportion of patients who lost  $\geq$ 15 letters was similar with both drugs at week 96. At the close of both studies, brolucizumab showed a well-tolerated overall safety profile.<sup>17,18</sup> Since then, brolucizumab has been approved in more than 70 countries worldwide.

In February 2020, the American Society of Retinal Specialists (ASRS) presented a safety update detailing 14 cases of retinal vasculitis (RV) in patients treated with brolucizumab (following the marketing of approximately 46,000 injections of the drug), of which 11 were reported with retinal vascular occlusion (RVO).<sup>19</sup> Since then, Novartis has received post-marketing reports of rare RVO and RVO-associated adverse events (RVO AEs) following brolucizumab administration.<sup>20–24</sup> As of March 2021, the post-marketing incidence rate of RV and/or RVO was 15.6 per 10,000 injections,<sup>25</sup> equivalent to 0.16% of treatments sold. In response to these reports, Novartis formed a nine-member Safety Review Committee (SRC), comprising global retina and uveitis specialists, ophthalmology and imaging experts from two external data monitoring committees, and an independent observer from the ASRS. The purpose of the SRC was to provide an independent, unblinded post hoc review of the IRI, endophthalmitis and RVO events detected in the HAWK and HARRIER studies. The SRC reviewed all patient images (60 eyes), determined whether the adverse events were drug-related or not and classified them as IOI, VR and/or OVR, regardless of the terminology of the version of the Medical Dictionary for Regulatory Activities [MedDRA]) used in the trials. The SRC concluded that any form of IOI was identified in 50 of the 1088 eyes treated with brolucizumab (4.6%, similar to that found in the HAWK and HARRIER studies). Of these 50 eyes with IOI, 36 eyes had concomitant RV (3.3%), of which 23 had concomitant RVO (2.1%). Despite the risk of vision loss associated with these events after brolucizumab injection, the overall incidence of moderate vision loss due to OVI remained low (0.7%) and the proportion of patients who lost $\geq$ 15 letters was similar between both treatment arms (brolucizumab, 7.4%; aflibercept, 7.7%).<sup>26</sup> Due to these findings, the brolucizumab label was updated.27 In the European Union, this update includes the terms "retinal vasculitis" and/or "retinal vascular occlusion", usually in the presence of intraocular inflammation, in sections 4.4 (special warnings and precautions for use) and 4.8 (undesirable effects).<sup>28</sup> The label warns that patients who develop these events should discontinue treatment and AEOI should be treated immediately.<sup>28</sup>

To date, the first evidence-based studies on the efficacy and safety of brolucizumab in real clinical practice have been published. Two retrospective observational studies on the safety of brolucizumab over 6 months in mostly pre-treated patients have been made possible by the US IRIS and Komodo databases. The detected rates of AEOI in both studies were 2.4% for IOI (including VR) and/or OVR and 0.6% for VR and/or OVR. Both registries had similar population sizes (IRIS, 10,654; Komodo, 11,161) and results consistent with each other and lower than those of the pivotal studies.<sup>29</sup> However, both studies have certain limitations: 1) there may be duplicate patients between studies; 2) there is no access to patient records; 3) some AEOI may not have been reported; 4) follow-up was only 6 months; and 5) the causal relationship between brolucizumab administration and AEOI could not be determined.

Other more recent observational studies, albeit with smaller population sizes, have concluded more mixed results: from reporting no AEOI<sup>30–32</sup> to reporting mild inflammatory events with spontaneous resolution<sup>33,34</sup> or inflammatory events of greater severity, but with varying rates.<sup>35–42</sup> All this evidence in clinical practice reported so far also reflects that brolucizumab treatment results in anatomical improvement in all types of patients (*naïve* and pre-treated), favouring improvement of visual acuity in *naïve* patients and its stabilisation, or even its increase,<sup>34,41,42</sup> in pre-treated patients with longer intervals.<sup>33,36–42</sup>

Although ocular inflammatory events have been widely reported in anti-VEGF treatment for ONAMD,<sup>43–55</sup> evidence of non-infectious cases of RV or RVO is limited.<sup>56–59</sup> Novartis therefore established an international *think tank* to understand the underlying causes of AEOI, the characteristics of patients at high risk for EAOI, and how to prevent, mitigate and treat EAOI. Although rare, these events can be associated with moderate to severe vision loss.<sup>26</sup> This paper proposes a series of recommendations based on published evidence and the authors' experience to implement the management of brolucizumab in the routine clinical practice of retinologists, to ensure patient safety and, in the event that EAOIs occur, to minimise their impact on vision.

### Patient profiling and risk-benefit stratification of brolucizumab

Information on the at-risk patient profile is still limited; however, the first evidence on the aetiology of brolucizumabrelated AEOI has been reported. Its late onset (on average 166 days since the start of treatment or 20 days since the last brolucizumab injection) suggested an immune-mediated cause.<sup>25</sup> Some of the independently published cases have suggested that inflammation after brolucizumab injection could be caused by local antibodies that may lead to the formation of immune complexes that, through a mechanism of delayed hypersensitivity, could cause vasculitis. In this regard, a recent study (BASICHR0049) has shown that blood samples from some patients with RV and/or RVO show: increased levels of neutralising anti-drug antibodies; 2) lymphocytes T that are activated after exposure to brolucizumab, and 3) increased platelet aggregation in the presence of brolucizumab and VEGF-A concentrations above physiological levels.<sup>28</sup> The authors of the paper suggest that these immune complexes could be formed by anti-drug antibodies, VEGF-A and brolucizumab.<sup>60</sup> Other causes proposed by other authors prior to the publication of the BASIC study results are

ARCH SOC ESP OFTALMOL. 2022; **xxx(xx)**: xxx-xxx

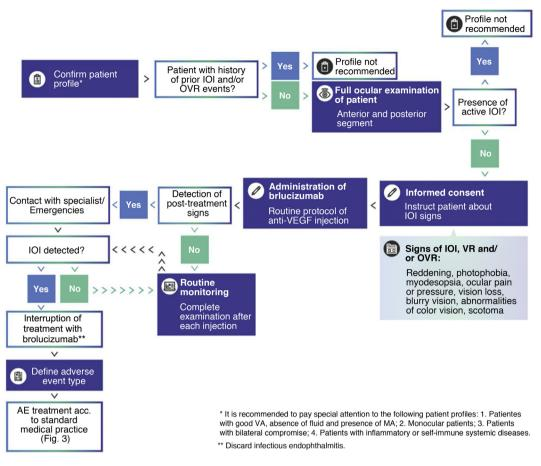

Figure 1 – Medical decision algorithm for brolucizumab treatment. It is recommended to confirm the patient's appropriate profile for brolucizumab treatment, perform a thorough examination of the patient prior to each injection, and routinely monitor the patient for IOI events. In the presence of active intraocular inflammation, brolucizumab treatment is contraindicated and should be discontinued.

AM: macular atrophy; VA: visual acuity; IOI: intraocular inflammation; VEGF: vascular endothelial growth factor; VR: retinal vasculitis; RVO: retinal vascular occlusion; VEGF: retinal vasculitis.

previous anti-VEGF treatment, previous IOI events, presence of certain human leukocyte antigens and comorbidities.<sup>20–23,29</sup>

So far, the HAWK and HARRIER studies are the largest and strongest clinical evidence of the efficacy and safety of brolucizumab. Of 1088 *naïve* patients treated with brolucizumab, 50 patients experienced treatment-related inflammatory adverse events.<sup>26</sup> More than 90% of the EAOIs were reported as mild or moderate by the investigators and 85.3% resolved without sequelae.<sup>25</sup> The mean age of patients presenting with this type of EAOI was 74 years and the majority of patients were female (74%).<sup>25,28</sup> A recent real-world clinical practice study based on patients with IOL reported to the ASRS revealed that in most cases the symptoms resolved and the mild loss of visual acuity was eventually recovered.<sup>61</sup> Based on these data and in agreement with health authorities, brolucizumab has a favourable benefit-risk profile. However, special attention is recommended for the following patient profiles (Fig. 1):

a) Patient profiles by risk factor: intraocular inflammation. 1)
 Patients with active IIO prior to brolucizumab injection.<sup>28</sup>
 A thorough examination of the patient prior to each injec-

tion is mandatory to detect signs of inflammation. If active OII is present, brolucizumab use is contraindicated.<sup>28,43,44</sup> Inflammation should be treated according to standard medical practice.<sup>62,63</sup> 2) Patients with a history of prior IIO and/or RVO events from prior anti-VEGF treatments or other causes.<sup>28</sup> Recent real-world clinical practice evidence studies revealed that patients with IIO and/or RVO events during the 12 months prior to the first brolucizumab injection were more likely to have similar events in the 6 months following the injection than patients with no history of such events.<sup>29</sup> 3) Although evidence is limited, patients with a history of autoimmune disease<sup>64</sup> or with systemic inflammatory changes may be potentially excludable because they may have a greater tendency to vascular inflammation. A published case series showed that 20 % of patients with a history of inflammation had underlying autoimmune diseases such as multiple sclerosis, Raynaud's phenomenon, hypothyroidism, Graves' disease and psoriasis.<sup>22</sup> In another series, 58 % of cases had arthritis, multiple sclerosis and hypothyroidism, all of which were autoimmune in nature.<sup>23</sup> In addition, two case reports of brolucizumab-related vasculitis showed a history of arthritis and hypothyroidism.<sup>20,21</sup>

b) Patient profiling by benefit-risk criteria. The clinical benefits and risks of brolucizumab apply to each treated eye and each injection. 1) Patients with good preservation of visual acuity, absence of fluid and presence of macular atrophy.
2) Monocular patients. In the HAWK and HARRIER studies, the overall rate of any form of IOI associated with loss of≥ 15 letters at the last visit was 0.7%.<sup>26</sup> Although rare, these events may be associated with moderate to severe vision loss.<sup>20-24</sup> 3) Patients with bilateral involvement. When treating patients bilaterally, it is advisable not to inject brolucizumab into both eyes at the same time until the underlying causes of AEOI are better understood.<sup>22,64</sup>

Major efforts are being made to investigate the root cause of these events. Although there are several hypotheses that are still being worked on, the underlying cause for the development of these inflammatory events is currently unknown. More information on the pathogenesis of OII will help to better support recommendations on patient profiling and riskbenefit stratification of brolucizumab.<sup>60</sup>

#### Brolucizumab treatment regimen

The approved dosing schedule for brolucizumab in patients with ONAMD based on the phase III HAWK and HARRIER clinical trials<sup>17,18</sup> is one interval every 8-12 weeks after the loading phase (initial 3 monthly injections).<sup>28</sup> Other brolucizumab treatment regimens are still under study. Given the preliminary results of the phase IIIa MERLIN study,<sup>65</sup> it is recommended that brolucizumab should not be given at intervals of less than 8 weeks after the initial loading phase.<sup>28,66</sup> The ongoing phase IIIb TALON<sup>67</sup> and TALON-EXT<sup>68</sup> clinical trials are evaluating the efficacy and safety of brolucizumab 6 mg compared to aflibercept 2 mg using a flexible treat-to-control (treat-and-extend) regimen in patients with AMD. These studies will provide new data on the use of brolucizumab at longer treatment intervals of up to 16 and 20 weeks, respectively. Evidence from actual long-term clinical practice in other countries will provide additional information on the management and scheduling of brolucizumab in clinical practice. Injection every 8-12 weeks after the loading phase remains an important and effective treatment option for patients with ONAMD<sup>28</sup>

### Mitigation of AEOIs and monitoring of brolucizumab treatment

In HAWK and HARRIER, approximately 50% of AIAEs occurred during the first 3 months of brolucizumab treatment, 75% during the first 6 months, and about 70% of cases occurred during the first 4 injections of the drug. However, some AEOIs were reported after 18 months from the start of treatment, after 8–10 injections of brolucizumab, and, in some cases, up to 72 days after the last injection.<sup>26</sup> More than 50% of AEOIs were classified as mild, and the vast majority resolved without complications.<sup>25</sup> Early detection and early treatment have

been shown to be key to minimising harm. Data from HAWK and HARRIER showed that signs of IOI preceded RV or RVO events in some patients,<sup>25,26</sup> suggesting that these IOIs can be mitigated by performing basic clinical procedures. If a mild adverse event of IIO is not detected early and the patient continues to be treated with brolucizumab, the adverse event may worsen and the patient may eventually develop RV and/or RVO (Fig. 2). Therefore, the medical community and scientific societies recommend that patients receiving brolucizumab during the first months of treatment should be monitored for possible symptoms associated with OVI at every scheduled visit (Fig. 1).

In HAWK and HARRIER, almost 25% of AEOIs were reported at unscheduled visits.<sup>25</sup> Therefore, it is important that physicians also educate patients to detect early the characteristic symptoms and signs of IOI. Patients should watch for signs such as redness, photophobia, eye pain or pressure, myodesopsia, visual field defects, blurred vision, colour vision abnormalities, metamorphopsia, scotoma or loss of vision<sup>61,69,70</sup> (Fig. 1). Reaction time is key to avoid severe RV or RVO conditions that ultimately affect vision. The patient should immediately inform the specialist or healthcare facility so that appropriate mitigation measures can be taken. In the presence of active IOI, brolucizumab treatment is contraindicated and should be discontinued (Fig. 1).

#### Intraocular inflammation

Prior to the initiation of brolucizumab treatment, the presence of active inflammation in the patient should be ruled out.<sup>28</sup> For this purpose, a complete examination of the anterior and posterior segment of the patient's eye should be performed in detail<sup>71</sup> (Fig. 1) to detect: 1) cells in the aqueous humour by slit-lamp examination of the anterior segment; 2) vitreous clouding by slit-lamp fundoscopy in mydriasis (colour fundus photography should also be considered), and 3) the presence of cells in the posterior hyaloid on OCT (Fig. 3). It is important not to confuse the presence of cells in the hyaloid with a posterior vitreous detachment. It is possible not to detect the presence of cells in the posterior hyaloid, although a certain turbidity preventing correct imaging.<sup>72,73</sup> In these cases, the ophthalmologist plays an important role in the early detection of IOI. In this regard, a recent post hoc analysis of OCT images of HAWK patients has found the presence of hyperreflective pre-retinal deposits prior to AEOI.<sup>74</sup> On imaging, these signs are similar to pre-retinal deposits found in other inflammatory retinal pathologies, although of different aetiology.75-78

It is essential to distinguish non-infectious IOI from infectious endophthalmitis, as these two conditions may have common clinical presentations, but have different management courses<sup>71,79</sup> (Fig. 1). Unlike non-infectious IOI, infectious endophthalmitis develops early, typically within the first week after intravitreal injection of anti-VEGF agent, and is characterised by acute or subacute onset of pain, discomfort, reduced visual acuity, epiphora, conjunctival hyperemia, chemosis, palpebral edema, hypopyon and anterior segment cellular and vitreous or fibrin reaction.<sup>71,80</sup> Samples of aqueous and vitreous humour can be taken to ascertain the nature of the infection, and this should be treated according to standard medical practice.<sup>71,81</sup> In contrast, IOI presents later after anti-VEGF injection (in the case of brolucizumab, on average 20 days

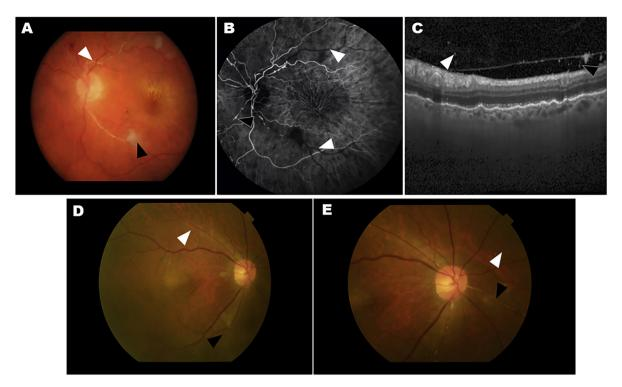

Figure 2 – Two cases of eyes with adverse events related to intraocular inflammation (IOI) from the HAWK and HARRIER studies. A–C, case 1: iridocyclitis and RVO. A) Fundus colour photograph shows retinal artery whitening compatible with retinal vascular occlusion (RVO, white arrowhead) and cotton-wool spot (black arrowhead). B) Fluorescein angiography in the venous phase demonstrating lack of retinal arteries perfusion (white arrowheads) and arterial *box-carrying* (black arrowhead). C) Optical coherence tomography (OCT) image showing the presence of cells in the vitreous in the posterior hyaloid. D–E, case 2: uveitis and RVO. Colour fundus photograph shows small, focal narrowing of retinal arterioles (white arrowhead) and occlusion (black arrowhead).

Figure courtesy of Michael Singer et al.,<sup>25</sup> licensed under Creative Commons 4.0 International License.

after the last injection) and usually does not present with hypopyon or the other acute signs. It is important to rule out any underlying infectious or systemic disease that may contribute to or aggravate these AEAIIs.

#### Retinal vasculitis and retinal vascular occlusion

During the first year of treatment, a complete eye examination is recommended prior to repeat treatment with brolucizumab to rule out any signs of OII (Fig. 1). If any of these signs are present (except in cases of anterior uveitis only), fluorescein angiography (FA) is recommended to confirm the diagnosis, better describe the nature of the adverse event and rule out the presence of RV or RVO<sup>22,26</sup> (Fig. 2). RV and RVO have varied clinical presentations and may be central, affecting the optic nerve and macula, peripheral or multifocal, affecting large and small vessels. RV usually first affects retinal arteries and later retinal veins with perivenular haemorrhages, with or without occlusive events.<sup>82</sup> Wide-field imaging techniques are recommended to review the central and peripheral retina, document the full extent of affected areas and detect any disease activity or progression that might be missed using conventional imaging.<sup>26,62,64</sup> In the absence of widefield imaging techniques, standard procedures should be used, imaging the peripheral sectors. Indocyanine green angiography (IGA) or angio-OCT (OCT-A) can be used at the discretion of the specialist to assess changes in vascular flow in the retinal vascular plexuses and choriocapillary vasculature<sup>22,82–85</sup> (Fig. 3).

In cases of retinal vasculitis, fundoscopy may be useful to reveal typical signs, such as perivascular sheathing (focal or multifocal),<sup>69,86</sup> but must be confirmed by FA. Delayed or absent perfusion in retinal arteries, hyperfluorescence of retinal vascular endothelium or late leakage of dye in dilated capillaries of the optic papilla on FA are signs of RV<sup>69,87</sup> (Fig. 3).

In cases of retinal vascular occlusion, fundus examination may be useful to reveal signs of ischemia, such as the presence of cotton-wool spots (typical in precapillary retinal arteriolar occlusions), retinal whitening, arterial sheathing and the cherry red spot in the macula seen in cases of acute central retinal artery occlusion. Other signs may include attenuation of retinal arteries, segmentation of retinal vessel blood flow (*box-carrying*), edema over the optic papilla, irregular venous gauges and intraretinal perivenular hemorrhages.<sup>70,87</sup> OCT imaging is recommended to detect the presence of cells in the posterior vitreous and to explore the thickness of the macula (presence of edema).<sup>69</sup> FA is recommended to confirm vascular occlusion, assess the degree of ischemia and define the affected area<sup>69,70,88</sup> (Fig. 3).

ARCH SOC ESP OFTALMOL. 2022;**xxx(xx)**:xxx-xxx

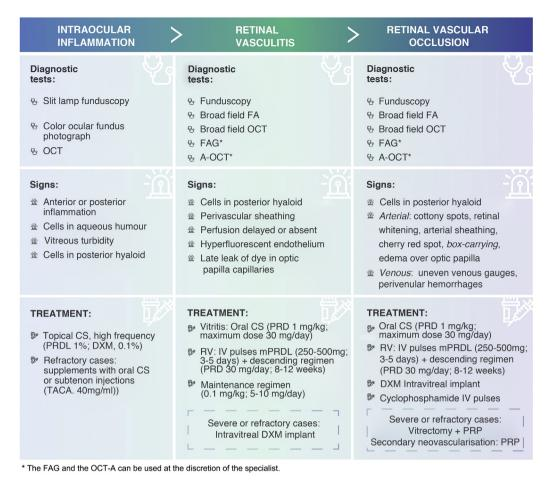

Figure 3 – Summary table of signs and treatments of adverse events associated with IIO (EAOI). Corticosteroids are the first-line therapeutic option for the treatment of OII. Depending on the severity of the inflammation, its course and location, clinicians should establish the route of administration, dose and dosage of treatment.

FA: fluorescein angiography; FAG: angiography with indocyanine green; PRP: panretinal photocoagulation; DXM: dexamethasone; IOI: intraocular inflammation; IV: intravenous; IVP: intravenous; mPRDL: methylprednisolone; OCT: optical coherence tomography; OCT-A: angio-OCT; RVO: retinal vascular occlusion; PRD: prednisone; PRDL: prednisolone; TACA: triamcinolone acetonide; RV: retinal vasculitis.

### Treatment of adverse events associated with inflammation

Recommendations for the treatment of AEOIs will be guided by standard medical practice and the severity of the adverse event. The duration and intensity of treatment administered will depend on the response of the individual patient. Ideally, such events should be treated by a retina or uveitis specialist.

In HAWK and HARRIER, the investigators reported more than 50% of IRI-related adverse events as mild, with a median duration of 54 days, 40% as moderate, with a median duration of 88 days, and less than 6% as severe, with a median duration of 237 days. More than 80% of EAOIs resolved without sequelae<sup>25</sup>; some without the need for treatment.<sup>22,25</sup> There was no correlation between the number of brolucizumab injections received and the severity of AIAE.<sup>25</sup> In some patients, signs of IIO preceded VR or OVR events,<sup>25,26</sup> so early detection and early treatment are key to prevent worsening of AEOIs and minimise damage to the patient's vision. Corticosteroids are the first-line therapeutic option for the treatment of IOI.<sup>89,90</sup> Therefore, once the diagnosis of IOI is confirmed, initiation of corticosteroid therapy is recommended. Depending on the severity of the inflammation, its course and location, physicians should establish the route of administration, dose and dosage of treatment (Fig. 3). If symptoms worsen with the use of corticosteroids, the infectious aetiology should be reconsidered<sup>62,63</sup> (Fig. 1).

Corticosteroid treatments can increase intraocular pressure (IOP)<sup>91</sup> and induce cataract formation.<sup>92</sup> IOP should be checked to rule out corticosteroid-induced ocular hypertension or inflammation. If necessary, IOP lowering medication (beta-blockers or carbonic anhydrase inhibitors) can be prescribed. For this reason, special attention should be paid to the patient's medical history to ensure that he or she is not at increased risk for a corticosteroid-induced side effect. In cases of intolerance, significant side effects or contraindications to corticosteroids, other treatment options such as immunomodulatory agents or non-steroidal agents can be considered.<sup>93</sup> However, at present, there is no evidence of the

ARCH SOC ESP OFTALMOL. 2022; **x x x(x x)**: XXX-XXX

effectiveness of these therapies in these conditions<sup>62,63</sup>; more information on the aetiology of brolucizumab-induced AEOIs will be needed to determine their therapeutic potential.

#### Anterior uveitis

Anterior chamber swelling without vascular inflammation is a mild adverse event, but may be the initial sign of more serious conditions. Before prescribing treatment for the adverse event, FA is recommended to make an accurate diagnosis and to rule out posterior uveitis or RV.<sup>22,26</sup> As a general rule, anterior uveitis can be well managed with topical corticosteroid therapy, preferably with high potency active substances (prednisolone acetate, 1%; dexamethasone, 0.1%) and at a high frequency (up to once an hour in cases of severe inflammation with a SUN score of + 3 or higher).<sup>90,94,95</sup> If there is no response, topical therapy can be supplemented with oral corticosteroids or subtenon injections (triamcinolone acetonide, 40 mg/ml).<sup>96</sup> The frequency should be reduced and the dose adjusted (or using less potent active ingredients) as the inflammation subsides. Anterior uveitis may require treatment for several weeks (Fig. 3).

### Posterior uveitis, retinal vasculitis and retinal vascular occlusion

If the inflammation involves the vitreous humour and/or the posterior segment of the eye, it is recommended to confirm the presence of retinal vasculitis by FA<sup>22,26</sup> and to reinforce treatment with an intensive course of intravitreal and/or systemic corticosteroids. It is important to carefully monitor RV patients early on to assess the extent and severity of vascular leakage and to identify any ischemic complications to allow timely intervention.<sup>70</sup> The onset of RV is a key moment, as ischemia and thus irreversible structural damage and visual impairment has not yet occurred.

If IOI consists of vitritis only, oral corticosteroids (approximately 1 mg/kg of prednisone equivalents; maximum dose 30 mg/day) are recommended. If, in addition, RV is found, intravenous methylprednisolone pulses (250-500 mg for 3-5 days) are recommended, followed by prednisone 30 mg/day in a tapering schedule for a period of 8-12 weeks depending on the clinical course of the event.97 The side effects of long-term systemic corticosteroid use are well known.<sup>98</sup> Therefore, ideally, steroid treatment should be withdrawn gradually. If necessary, it should be gradually tapered to a maintenance dose (0.1 mg/kg; 5-10 mg/day)<sup>99</sup> (Fig. 3). An alternative to methylprednisolone pulses, or as adjunctive treatment in severe or refractory cases, is intravitreal implantation of dexamethasone<sup>100</sup> (Fig. 3). However, it is preferable to avoid intraocular treatment in such cases. Intravitreal implantation of fluocinolone is not recommended because the onset of its effect is late (up to one month in some cases) and its duration is too long for these cases (up to 3 years).<sup>101</sup> In the case of occlusive vasculitis, higher doses of methylprednisolone (500 mg pulses for 3–5 days), initial dexamethasone implantation or even intravenous pulses of cyclophosphamide can be considered, in which case collaboration with the internal medicine, rheumatology or immunology departments is recommended. In these cases, vitrectomy associated with

panretinal photocoagulation may be an alternative with potential benefit<sup>22,23</sup>; however, clinical evidence on this option is limited (Fig. 3).

It is very important to closely monitor patients with retinal vascular occlusive events. Severe ischemic conditions may develop secondary neovascularisation. Panretinal photocoagulation can be used in case of secondary neovascularisation and considered in patients with extensive peripheral ischemia before the appearance of new vessels<sup>62</sup> (Fig. 3).

#### Conclusions

So far, the HAWK and HARRIER studies are the most recent and robust clinical evidence on the efficacy and safety of brolucizumab.<sup>17,18</sup> Early data in real clinical practice provide preliminary evidence on the incidence and management of AIAEs; however, these are limited by small sample sizes and short follow-up periods of the studies from which they have been obtained.<sup>29-42</sup> In addition to standard safety reporting, a systematic, multi-pronged analysis is currently underway in an effort to better understand the nature of AEOIs following brolucizumab treatment and how to address them.<sup>25,26,62,64</sup>

Current anti-VEGF treatments have proven to be effective and safe in the management of AMD; however, there are still significant unmet needs for these therapies.<sup>7,9,14,15</sup> Brolucizumab is a new generation anti-VEGF capable of providing effective disease control with improved durability.<sup>17,18</sup> Although IOIs (VR and OVR) detected during the commercialisation of brolucizumab are generally rare<sup>28</sup> and affordable to manage if detected early, they may be associated with a loss of visual acuity.<sup>26,62</sup> Treatment with brolucizumab therefore requires: 1) detailed initial assessment to rule out patients with profiles not recommended for brolucizumab; 2) screening of the patient before each injection to rule out the presence of active inflammation; 3) monitoring for warning signs for early detection of possible IOIs, especially during the first 6 months of treatment; and 4) immediate treatment of IOIs develop (Fig. 1).

Patients treated with brolucizumab should be made aware and take an active role in the monitoring process. They should be educated to identify early symptoms of ocular inflammation and be made aware of the importance of early treatment. These symptoms are warning signs that should not be ignored by the patient, but should be reported immediately to the relevant health centre (Fig. 1). It is advisable for the specialist to share educational information with them, whether linked to the Novartis Risk Management Plan or associated with hospital protocols. In addition, it is desirable to inform and train hospital emergency departments so they know how to care for and explore these patients, and identify and manage this type of adverse event.

NEAMD is a condition that requires strict treatment and monitoring,<sup>7</sup> which is very resource-intensive.<sup>102</sup> In this sense, brolucizumab is a different and necessary therapeutic alternative that meets important unmet needs. The recommendations proposed in this study are based on the evidence published to date and on the authors' experience in order to implement correct management of brolucizumab by the oph-thalmological community, guarantee patient safety and, in

the event of an IOI, minimise its impact on vision. Evidence from actual long-term clinical practice in other countries and the results of the research conducted so far will provide additional information on how to manage brolucizumab in clinical practice.

### Endorsements

This work has the scientific endorsement of the Spanish Society of Retina and Vitreous (SERV) and the Spanish Society of Ocular Inflammation (SEIOC).

### Funding

The services of BCNscience for the drafting and translation of this manuscript have been contracted in collaboration with Novartis Farmacéutica S.A.

### Authors' contribution

All authors have contributed equally to the preparation, drafting and revision of the manuscript. This paper has been developed based on published scientific evidence and the authors' experience. The content of the manuscript has been independently chosen and developed by the authors. Novartis Farmacéutica S.A. has contributed funding for the writing and translation services of the text, but has not participated in the preparation, review and/or approval of the manuscript.

### **Conflicts of interest**

Alejandro Fonollosa has consulted for Novartis, Bayer and Brill, and has held paid conferences for Abbvie, Allergan and Brill.

Roberto Gallego-Pinazo has been a consultant for Carl Zeiss Meditec, Novartis, ORA Clinical and Roche, has held paid conferences for Alimera, Allergan, Heidelberg Engineering, Horus Pharma, Novartis, NTC Pharma and Roche, and has worked as a researcher for Celltrion, Ionis, Iveric BioPharma, Novartis and Roche.

Laura Sararols has been a consultant for Novartis, Bayer, Allergan and Roche, and has worked as a researcher for Celltrion, Chengdu Khanghon, Ionis, Iveric BioPharma, Novartis, Bayer and Roche.

Alfredo Adán has been a consultant, paid lecturer and researcher for Novartis, Bayer, Abbvie and Alimera.

Maribel López Gálvez has been a consultant for Novartis, Bayer, Allergan, Roche, Alimera and Ferrer.

Marta S. Figueroa has been a consultant for Novartis, Bayer, Allergan, Roche, Alcon and Zeiss, and has worked as a researcher for Novartis, Roche, Allergan, Chengdu Kanghong Biothechnology, Gyroscope, Celltrion and Opthea Limited.

Other than those mentioned, the authors have no other relevant affiliations or financial holdings with any organisation or entity with a financial interest or conflict with the subject matter or materials discussed in the manuscript.

#### REFERENCES

- 1. Kent C. Macular degeneration: is laser still relevant? Rev Ophthalmol. 2009 [Accessed June 2021]. Available from: https://www.reviewofophthalmology.com/article/maculardegeneration-is-laser-still-relevant
- Sharma A, Bandello F, Kuppermann BD, Makam D. Wet AMD in 2018: drugs in development. Research efforts are going beyond targeting VEGF. Retin Physician. 2018;15:40–5 [Accessed June 2021]. Available from: https://www. retinalphysician.com/issues/2018/april-2018/wet-amd-in-2018-drugs-in-dr
- Bloch SB, Larsen M, Munch IC. Incidence of legal blindness from age-related macular degeneration in Denmark: year 2000 to 2010. Am J Ophthalmol. 2012;153:209–13.e2, http://dx.doi.org/10.1016/j.ajo.2011.10.016.
- Bressler NM, Doan QV, Varma R, Lee PP, Suñer IJ, Dolan C, et al. Estimated cases of legal blindness and visual impairment avoided using ranibizumab for choroidal neovascularization: non-Hispanic white population in the United States with age-related macular degeneration. Arch Ophthalmol. 2011;129:709–17, http://dx.doi.org/10.1001/archophthalmol.2011.140.
- Skaat A, Chetrit A, Belkin M, Kinori M, Kalter-Leibovici O. Time trends in the incidence and causes of blindness in Israel. Am J Ophthalmol. 2012;153:214–21.e1, http://dx.doi.org/10.1016/j.ajo.2011.08.035.
- Borooah S, Jeganathan VS, Ambrecht AM, Oladiwura D, Gavin M, Dhillon B, et al. Long-term visual outcomes of intravitreal ranibizumab treatment for wet age-related macular degeneration and effect on blindness rates in south-east Scotland. Eye (Lond). 2015;29:1156–61, http://dx.doi.org/10.1038/eye.2015.83.
- 7. Abreu-González R, Pina Marín B, Gómez-Baldó L, Gallego-Pinazo R, en representación de los investigadoresdel estudio AMD-MANAGE (comunicación personal). [Accessed November 2021]. Available from: Evaluación de la carga de la enfermedad en pacientes con degeneración macular asociada a la edad neovascular en España: resultados del estudio AMD-MANAGE. 48º Congreso Sociedad Canaria de Oftalmología; 2021 http://sociedadcanariadeoftalmologia. com/video-congreso-2021-viernes/
- 8. Arias Barquet L, Esteban Vega AI, García Arumí J, HidalgoVega A, Ruiz Moreno JM, Sánchez Fierro J. Objetivo DMAE: Situación actual y propuestas de mejora para la atención sociosanitaria de la DMAE. Barcelona: Nephila HealthPartnership, S.L.; 2020.
- Monés J, Singh RP, Bandello F, Souied E, Liu X, Gale R. Undertreatment of neovascular age-related macular degeneration after 10 years of anti-vascular endothelial growth factor therapy in the real world: the need for a change of mindset. Ophthalmologica. 2020;243:1–8, http://dx.doi.org/10.1159/000502747.
- Chakravarthy U, Williams M, AMD Guidelines Group. The Royal College of Ophthalmologists Guidelines on AMD: Executive Summary [published correction appears in Eye (Lond). 2013 Dec;27(12):1432. multiple investigator names added]. Eye (Lond). 2013;27:1429–31, http://dx.doi.org/10.1038/eye.2013.233.
- Schmidt-Erfurth U, Chong V, Loewenstein A, Larsen M, Souied E, Schlingemann R, et al. Guidelines for the management of neovascular age-related macular degeneration by the European Society of Retina Specialists (EURETINA). Br J Ophthalmol. 2014;98:1144–67, http://dx.doi.org/10.1136/bjophthalmol-2014-305702.
- 12. Flaxel CJ, Adelman RA, Bailey ST, Fawzi A, Lim JI, Vemulakonda GA, et al. Age-related macular degeneration

preferred practice pattern<sup>®</sup>. Ophthalmology. 2020;127:P1–65, http://dx.doi.org/10.1016/j.ophtha.2019.09.024.

- 13. Guía de Práctica Clínica de la SERV: Tratamiento de la Degeneración Macular Asociada a la Edad (DMAE) Exudativa y Atrófica; 2014 [Accessed June 2021]. Available from: https://serv.es/wp-content/descargasWP/documentacion Medica/Guia\_SERV\_01\_segundaRevision.pdf
- Singer M. Two-Year Real-World Treat and Extend Patterns and Fluid Outcomes Among Neovascular Age-Related Macular Degeneration Patients Treated With Anti-VEGFs. ARSRS 2020 Annual Meeting (comunicación personal). [Accessed September 2021]. Available from: https://www.asrs.org/content/documents/asrs-2020annual-meeting-program\_6.30.20.pdf.
- Chandra S, Arpa C, Menon D, Khalid H, Hamilton R, Nicholson L, et al. Ten-year outcomes of antivascular endothelial growth factor therapy in neovascular age-related macular degeneration. Eye (Lond). 2020;34:1888–96, http://dx.doi.org/10.1038/s41433-020-0764-9.
- Nguyen QD, Das A, Do DV, Dugel PU, Gomes A, Holz FG, et al. Brolucizumab: evolution through preclinical and clinical studies and the implications for the management of neovascular age-related macular degeneration. Ophthalmology. 2020;127:963–76, http://dx.doi.org/10.1016/j.ophtha.2019.12.031.
- Dugel PU, Koh A, Ogura Y, Jaffe GJ, Schmidt-Erfurth U, Brown DM, et al. HAWK and HARRIER: Phase 3, multicenter, randomized, double-masked trials of brolucizumab for neovascular age-related macular degeneration. Ophthalmology. 2020;127:72–84, http://dx.doi.org/10.1016/j.ophtha.2019.04.017.
- Dugel PU, Singh RP, Koh A, Ogura Y, Weissgerber G, Gedif K, et al. HAWK and HARRIER: ninety-six-week outcomes from the phase 3 trials of brolucizumab for neovascular age-related macular degeneration. Ophthalmology. 2021;128:89–99,

http://dx.doi.org/10.1016/j.ophtha.2020.06.028.

- 19. Beovu Update for ASRS Members. [Accessed June 2021]. Available from:
- https://www.asrs.org/clinical/clinical-updates. 20. Haug SJ, Hien DL, Uludag G, Ngoc TTT, Lajevardi S, Halim MS, et al. Retinal arterial occlusive vasculitis following intravitreal brolucizumab administration. Am J Ophthalmol Case Rep. 2020;18:100680, http://dx.doi.org/10.1016/j.ajoc.2020.100680.
- 21. Jain A, Chea S, Matsumiya W, Halim MS, Yaşar Ç, Kuang G, et al. Severe vision loss secondary to retinal arteriolar occlusions after multiple intravitreal brolucizumab administrations. Am J Ophthalmol Case Rep. 2020;18:100687, http://dx.doi.org/10.1016/j.ajoc.2020.100687.
- Witkin AJ, Hahn P, Murray TG, Arevalo JF, Blinder KJ, Choudhry N, et al. Occlusive retinal vasculitis following intravitreal brolucizumab. J Vitreoretin Dis. 2020;4:269–79, http://dx.doi.org/10.1177/2474126420930863.
- Baumal CR, Spaide RF, Vajzovic L, Freund KB, Walter SD, John V, et al. Retinal vasculitis and intraocular inflammation after intravitreal injection of brolucizumab. Ophthalmology. 2020;127:1345–59,

http://dx.doi.org/10.1016/j.ophtha.2020.04.017.

- Kondapalli SSA. Retinal vasculitis after administration of brolucizumab resulting in severe loss of visual acuity. JAMA Ophthalmol. 2020;138:1103–4, http://dx.doi.org/10.1001/jamaophthalmol.2020.2810.
- 25. Singer M, Albini TA, Seres A, Baumal CR, Parikh S, Gale R, et al. Clinical characteristics and outcomes of eyes with intraocular inflammation after brolucizumab: post hoc analysis of HAWK and HARRIER. Ophthalmol Retina. 2021;6:97–108, http://dx.doi.org/10.1016/j.oret.2021.05.003.

- 26. Monés J, Srivastava SK, Jaffe GJ, Tadayoni R, Albini TA, Kaiser PK, et al. Risk of inflammation, retinal vasculitis, and retinal occlusion-related events with brolucizumab: post hoc review of HAWK and HARRIER. Ophthalmology. 2020;128, http://dx.doi.org/10.1016/j.ophtha.2020.11.011.
- European Medicines Agency (EMA) approves safety label update for Novartis Beovu<sup>®</sup>. [Accessed June 2021]. Available from: https://www.novartis.com/news/media-releases/ european-medicines-agency-ema-approves-safety-labelupdate-novartis-beovu.
- Beovu<sup>®</sup> [summary of product characteristics] [Accessed January 2021]. Available from: https://www.ema.europa. eu/en/documents/product-information/beovu-epar-productinformation\_en.pdf.
- 29. Khanani AM, Zarbin MA, Barakat MR, Albini TA, Kaiser PK, Agashivala BGN, et al. Safety outcomes of brolucizumab in neovascular age-related macular degeneration: results from the iris registry and komodo healthcare map. JAMA Ophthalmol. 2021;140:20–1458528, http://dx.doi.org/10.1001/jamaophthalmol.2021.4585.
- Avaylon J, Lee S, Gallemore RP. Case series on initial responses to intravitreal brolucizumab in patients with recalcitrant chronic wet age-related macular degeneration. Int Med Case Rep J. 2020;13:145–52, http://dx.doi.org/10.2147/IMCRJ.S252260.
- Sharma A, Kumar N, Parachuri N, Sadda SR, Corradetti G, Heier J, et al. Brolucizumab-early real-world experience: BREW study. Eye (Lond). 2021;35:1045–7, http://dx.doi.org/10.1038/s41433-020-1111-x.
- Rave V, Sharma K, Wagner A, Kapoor K. Real-world analysis of brolucizumab in neovascular AMD. ARVO 2021 Annual Meeting (comunicación personal). [Accessed September 2021]. Available from: https://iour.arvieumala.arv/article.appr/articleid. 2772822

https://iovs.arvojournals.org/article.aspx?articleid=2772823.

- Enríquez AB, Baumal CR, Crane AM, Witkin AJ, Lally DR, Liang MC, et al. Early experience with brolucizumab treatment of neovascular age-related macular degeneration. JAMA Ophthalmol. 2021;139:441–8, http://dx.doi.org/10.1001/jamaophthalmol.2020.7085.
- Montesel A, Bucolo C, Sallo FB, Eandi CM. Short-term efficacy and safety outcomes of brolucizumab in the real-life clinical practice. Front Pharmacol. 2021;12:720345, http://dx.doi.org/10.3389/fphar.2021.720345.
- 35. Matsumoto H, Hoshino J, Mukai R, Nakamura K, Akiyama H. Short-term outcomes of intravitreal brolucizumab for treatment-naïve neovascular age-related macular degeneration with type 1 choroidal neovascularization including polypoidal choroidal vasculopathy. Sci Rep. 2021;11:6759, http://dx.doi.org/10.1038/s41598-021-86014-7.
- 36. Bulirsch LM, Saßmannshausen M, Nadal J, Liegl R, Thiele S, Holz FG. Short-term real-world outcomes following intravitreal brolucizumab for neovascular AMD: SHIFT study. Br J Ophthalmol. 2021;0:1–7, http://dx.doi.org/10.1136/bjophthalmol-2020-318672.
- 37. Maruko I, Okada AA, Iida T, Hasegawa T, Izumi T, Kawai M, et al. Brolucizumab-related intraocular inflammation in Japanese patients with age-related macular degeneration: a short-term multicenter study. Graefes Arch Clin Exp Ophthalmol. 2021;259:2857–9, http://dx.doi.org/10.1007/s00417-021-05136-w.
- Hamou SJ, Raimondo CD, Weber P, Woods BC. A retrospective study on the use of brolucizumab for the treatment of NVAMD: A 1-year private practice experience. ARVO 2021 Annual Meeting (comunicación personal). [Accessed September 2021]. Available from: https://iovs.arvojournals.org/article.aspx?articleid=2773390.
- Aziz A.A., Khanani A.M., London N., Hagen M.M., Danzig C.J., Kulkarni A.D. et al. Real World Efficacy and Safety of

Brolucizumab in Neovascular AMD: The REBEL Study. ARVO 2021 Annual Meeting (comunicación personal). [Accessed September 2021]. Available from:

- https://iovs.arvojournals.org/article.aspx?articleid=2772808.
- Walter SD, Saba NJ. Real-world efficacy and safety of brolucizumab. ARVO 2021 Annual Meeting (comunicación personal). [Accessed September 2021]. Available from: https://iovs.arvojournals.org/article.aspx?articleid=2774044.
- 41. Haensli C, Pfister IB, Garweg JG. Switching to brolucizumab in neovascular age-related macular degeneration incompletely responsive to ranibizumab or aflibercept: real-life 6 month outcomes. J Clin Med. 2021;10:2666, http://dx.doi.org/10.3390/jcm10122666.
- 42. Bilgic A, Kodjikian L, March de Ribot F, Vasavada V, Gonzalez-Cortes JH, Abukashabah A, et al. Real-world experience with brolucizumab in wet age-related macular degeneration: the REBA study. J Clin Med. 2021;10:2758, http://dx.doi.org/10.3390/jcm10132758.
- Lucentis<sup>®</sup> [summary of product characteristics] [Accessed June 2021]. Available from: https://www.ema.europa.eu/en/ documents/product-information/lucentis-epar-productinformation\_es.pdf.
- 44. Eylea<sup>®</sup> [summary of product characteristics] [Accessed June 2021]. Available from: https://www.ema.europa.eu/en/ documents/product-information/eylea-epar-product-information\_es.pdf.
- 45. Georgopoulos M, Polak K, Prager F, Prünte C, Schmidt-Erfurth U. Characteristics of severe intraocular inflammation following intravitreal injection of bevacizumab (Avastin). Br J Ophthalmol. 2009;93:457–62, http://dx.doi.org/10.1136/bjo.2008.138479.
- Ness T, Feltgen N, Agostini H, Böhringer D, Lubrich B. Toxic vitreitis outbreak after intravitreal injection. Retina. 2010;30:332–8, http://dx.doi.org/10.1097/iae.0b013e3181baf691.
- Agrawal S, Joshi M, Christoforidis JB. Vitreous inflammation associated with intravitreal anti-VEGF pharmacotherapy. Mediators Inflamm. 2013;2013:943409, http://dx.doi.org/10.1155/2013/943409.
- Goldberg RA, Shah CP, Wiegand TW, Heier JS. Noninfectious inflammation after intravitreal injection of aflibercept: clinical characteristics and visual outcomes. Am J Ophthalmol. 2014;158:733–7.e1, http://dx.doi.org/10.1016/j.ajo.2014.06.019.
- 49. Fine HF, Roth DB, Shah SP, Haque T, Wheatley HM. Frequency and characteristics of intraocular inflammation after aflibercept injection. Retina. 2015;35:681–6, http://dx.doi.org/10.1097/IAE.00000000000398.
- Hahn P, Chung MM, Flynn HW Jr, Huang SS, Kim JE, Mahmoud TH, et al. Postmarketing analysis of aflibercept-related sterile intraocular inflammation. JAMA Ophthalmol. 2015;133:421–6, http://dx.doi.org/10.1001/jamaophthalmol.2014.5650.
- Kim JY, You YS, Kwon OW, Kim SH. Sterile Inflammation after Intravitreal Injection of Aflibercept in a Korean Population. Korean J Ophthalmol. 2015;29:325–30, http://dx.doi.org/10.3341/kjo.2015.29.5.325.
- Knickelbein JE, Chew EY, Sen HN. Intraocular inflammation following intravitreal injection of anti-VEGF medications for neovascular age-related macular degeneration. Ophthalmic Epidemiol. 2016;23:69–70,

http://dx.doi.org/10.3109/09286586.2015.1122067.

53. Souied EH, Dugel PU, Ferreira A, Hashmonay R, Lu J, Kelly SP. Severe ocular inflammation following ranibizumab or aflibercept injections for age-related macular degeneration: a retrospective claims database analysis. Ophthalmic Epidemiol. 2016;23:71–9, http://dx.doi.org/10.3109/09286586.2015.1090004.

- 54. Kaya M, Öner FH, Akbulut Yağcı B, Ataş F, Öztürk T. Non-infectious intraocular inflammation following intravitreal anti-vascular endothelial growth factor injection. Turk J Ophthalmol. 2021;51:32–7, http://dx.doi.org/10.4274/tjo.galenos.2020.84042.
- Cox JT, Eliott D, Sobrin L. Inflammatory complications of intravitreal anti-VEGF injections. J Clin Med. 2021;10:981, http://dx.doi.org/10.3390/jcm10050981.
- 56. Mansour AM, Bynoe LA, Welch JC, Pesavento R, Mahendradas P, Ziemssen F, et al. Retinal vascular events after intravitreal bevacizumab. Acta Ophthalmol. 2010;88:730–5, http://dx.doi.org/10.1111/j.1755-3768.2009.01535.x.
- 57. Chuang LH, Wang NK, Chen YP, Wu WC, Lai CC. Mature vessel occlusion after anti-VEGF treatment in a retinal arteriovenous malformation. BMC Ophthalmol. 2013;13:60, http://dx.doi.org/10.1186/1471-2415-13-60.
- Gao X, Borkar D, Obeid A, Hsu J, Ho AC, Garg SJ. Incidence of retinal artery occlusion following intravitreal antivascular endothelial growth factor injections. Acta Ophthalmol. 2019;97:e938–9, http://dx.doi.org/10.1111/aos.14058.
- 59. Do D. Absence of safety signal for occlusive retinal vasculitis with intravitreal aflibercept injection. Retina Society 2020 Annual Meeting (comunicación personal). [Accessed June 2021]. Available from: https://avenue.live/retina-society/ presentations/do-diana-absence-of-safety-signal.pdf.
- 60. Schmouder RL, Maciejewski B, Karle A, Glick J, Rubic-Schneider T, Ledieu D, et al. Immunologic features of Beovu<sup>®</sup>-associated retinal vasculitis / retinal vascular occlusion. EURETINA 2021 Annual Meeting (comunicación personal). [Accessed September 2021]. Available from: https://d2jcwvonf1bqhq.cloudfront.net/wp-content/ uploads/2020/12/12161221/EURETINA-2021-Virtual-Abstracts-Free-Papers-2.pdf.
- Witkin AJ, Hahn P, Murray TG, Arevalo JF, Blinder KJ, Choudhry N, et al. Brolucizumab-associated intraocular inflammation in eyes without retinal vasculitis. J Vitreoretin Dis. 2021;5:326–32, http://dx.doi.org/10.1177/2474126420975303.
- 62. Baumal CR, Bodaghi B, Singer M, Tanzer DJ, Seres A, Joshi MR, et al. Expert opinion on management of intraocular inflammation, retinal vasculitis, and vascular occlusion after brolucizumab treatment. Ophthalmol Retina. 2021;5:519–27, http://dx.doi.org/10.1016/j.oret.2020.09.020.
- Holz FG, Heinz C, Wolf A, Hoerauf H, Pleyer U. IntraokulareEntzündungen bei Brolucizumab-Anwendung:Patientenmanagement — Diagnose — Therapie [Intraocularinflammation with brolucizumab use: Patientmanagement-diagnosis-therapy]. Ophthalmologe. 2021;118:248–56, http://dx.doi.org/10.1007/s00347-021-01321-8.
- 64. Sharma A, Kumar N, Parachuri N, Kuppermann BD, Bandello F, Regillo CD, et al. Brolucizumab-foreseeable workflow in the current scenario. Eye (Lond). 2021;35:1548–50, http://dx.doi.org/10.1038/s41433-020-01324-w.
- 65. NCT03710564. Study of safety and efficacy of brolucizumab 6 mg dosed every 4 weeks compared to aflibercept 2 mg dosed every 4 weeks in patients with retinal fluid despite frequent anti-VEGF injections (MERLIN). [Accessed June 2021]. Available from:
- https://clinicaltrials.gov/ct2/show/NCT03710564.
- 66. Novartis reports one year results of Phase III MERLIN study evaluating Beovu<sup>®</sup> every four week dosing and provides update on Beovu clinical program. [Accessed June 2021]. Available from: https://www.novartis.com/news/ media-releases/novartis-reports-one-year-results-phase-iiimerlin-study-evaluating-beovu-every-four-week-dosingand-provides-update-beovu-clinical-program.

 NCT04005352. Study to assess the efficacy and safety of brolucizumab 6 mg compared to aflibercept 2 mg in a treat-to-control regimen (TALON). [Accessed June 2021]. Available from:

https://clinicaltrials.gov/ct2/show/NCT04005352.

- 68. NCT04597632. An extension study assessing the efficacy and safety of brolucizumab in a treat-to-control regimen in patients with neovascular age-related macular degeneration who have completed the CRTH258A2303 (TALON) study (TALON Ext). [Accessed June 2021]. Available from: https://clinicaltrials.gov/ct2/show/NCT04597632.
- Abroug N, Zina S, Khairallah M, Ksiaa I, Kechida M, Ben Amor H, et al. Diagnosing retinal vasculitis and its implications for treatment. Exp Rev Ophthalmol. 2019;14:151e167, http://dx.doi.org/10.1080/17469899.2019.1613153.
- Flaxel CJ, Adelman RA, Bailey ST, Fawzi A, Lim JI, Vemulakonda GA, et al. Retinal and ophthalmic artery occlusions preferred practice pattern<sup>®</sup>. Ophthalmology.

2020;127:259–87, http://dx.doi.org/10.1016/j.ophtha.2019.09.028.

- Agrawal RV, Murthy S, Sangwan V, Biswas J. Current approach in diagnosis and management of anterior uveitis. Indian J Ophthalmol. 2010;58:11–9, http://dx.doi.org/10.4103/0301-4738.58468.
- Invernizzi A, Cozzi M, Staurenghi G. Optical coherence tomography and optical coherence tomography angiography in uveitis: a review. Clin Exp Ophthalmol. 2019;47:357–71, http://dx.doi.org/10.1111/ceo.13470.
- Keane PA, Karampelas M, Sim DA, Sadda SR, Tufail A, Sen HN, et al. Objective measurement of vitreous inflammation using optical coherence tomography. Ophthalmology. 2014;121:1706–14,

http://dx.doi.org/10.1016/j.ophtha.2014.03.006.

- 74. Ehlers JP. The Safety-specific, Next-Generation (SAGE) Optical Coherence Tomography (OCT) analysis from HAWK: preliminary findings associated with intraocular inflammation (comunicación personal). EURETINA 2021 Annual Meeting. [Accessed June 2021]. Available from: https://www.euretina.org/resource/prize-papers-9-amd-iii/.
- Reddy S, Cunningham ET Jr, Spaide RF. Syphilitic retinitis with focal inflammatory accumulations. Ophthalmic Surg Lasers Imaging. 2006;37:429–31, http://dx.doi.org/10.3928/15428877-20060901-13.
- Fu EX, Geraets RL, Dodds EM, Echandi LV, Colombero D, McDonald HR, et al. Superficial retinal precipitates in patients with syphilitic retinitis. Retina. 2010;30:1135–43, http://dx.doi.org/10.1097/IAE.0b013e3181cdf3ae.
- 77. Pichi F, Veronese C, Lembo A, Invernizzi A, Mantovani A, Herbort CP, et al. New appraisals of Kyrieleis plaques: a multimodal imaging study. Br J Ophthalmol. 2017;101:316–21,

http://dx.doi.org/10.1136/bjophthalmol-2015-308246.

- Invernizzi A, Agarwal AK, Ravera V, Mapelli C, Riva A, Staurenghi G, et al. Comparing optical coherence tomography findings in different aetiologies of infectious necrotising retinitis. Br J Ophthalmol. 2018;102:433–7, http://dx.doi.org/10.1136/bjophthalmol-2017-310210.
- Subbiah S, McAvoy CE, Best JL. Retinal vasculitis as an early sign of bacterial post-operative endophthalmitis. Eye (Lond). 2010;24:1410–1, http://dx.doi.org/10.1038/eye.2010.18.
- Rayess N, Rahimy E, Storey P, Shah CP, Wolfe JD, Chen E, et al. Postinjection endophthalmitis rates and characteristics following intravitreal bevacizumab, ranibizumab, and aflibercept. Am J Ophthalmol. 2016;165:88–93, http://dx.doi.org/10.1016/j.ajo.2016.02.028.
- 81. Schwartz SG, Flynn HW, Emerson GG, Choudhry N, Ferrone PJ, Goldberg RA, et al. Distinguishing between infectious

endophthalmitis and noninfectious inflammation following intravitreal anti-VEGF Injection. J Vitreoretin Dis. 2018;3:42–4, http://dx.doi.org/10.1177/2474126418806832.

- Tranos P, Karasavvidou EM, Gkorou O, Pavesio C. Opticalcoherence tomography angiography in uveitis. J Ophthalmic Inflamm Infect. 2019;9:21, http://dx.doi.org/10.1186/s12348-019-0190-y.
- Rosenbaum JT, Sibley CH, Lin P. Retinal vasculitis. Curr Opin Rheumatol. 2016;28:228–35, http://dx.doi.org/10.1097/BOR.00000000000271.
- 84. Herbort CP. Fluorescein and indocyanine green angiography for uveitis. Middle East Afr J Ophthalmol. 2009;16:168–87, http://dx.doi.org/10.4103/0974-9233.58419.
- El-Asrar AM, Herbort CP, Tabbara KF. A clinical approach to the diagnosis of retinal vasculitis. Int Ophthalmol. 2010;30:149–73, http://dx.doi.org/10.1007/s10792-009-9301-3.
- Levy-Clarke GA, Nussenblatt R. Retinal vasculitis. Int Ophthalmol Clin. 2005;45:99–113, http://dx.doi.org/10.1097/01.iio.0000155905.95303.1d.
- Mehta N, Marco RD, Goldhardt R, Modi Y. Central retinal artery occlusion: acute management and treatment. Curr Ophthalmol Rep. 2017;5:149–59, http://dx.doi.org/10.1007/s40135-017-0135-2.
- Gao SS, Jia Y, Zhang M, Su JP, Liu G, Hwang TS, et al. Optical coherence tomography angiography. Invest Ophthalmol Vis Sci. 2016;57:27–36, http://dx.doi.org/10.1167/iovs.15-19043.
- Cunningham ET Jr, Wender JD. Practical approach to the use of corticosteroids in patients with uveitis. Can J Ophthalmol. 2010;45:352–8, http://dx.doi.org/10.3129/i10-081.
- Valdes LM, Sobrin L. Uveitis therapy: the corticosteroid options. Drugs. 2020;80:765–73, http://dx.doi.org/10.1007/s40265-020-01314-y.
- 91. Phulke S, Kaushik S, Kaur S, Pandav SS. Steroid-induced glaucoma: an avoidable irreversible blindness. J Curr Glaucoma Pract. 2017;11:67–72, http://dx.doi.org/10.5005/jp-journals-10028-1226.
- 92. Skalka HW, Prchal JT. Effect of corticosteroids on cataract formation. Arch Ophthalmol. 1980;98:1773–7, http://dx.doi.org/10.1001/archopht.1980.01020040625007.
- Dick AD, Rosenbaum JT, Al-Dhibi HA, Belfort R Jr, Brézin AP, Chee SP, et al. Guidance on noncorticosteroid systemic immunomodulatory therapy in noninfectious uveitis: Fundamentals Of Care for UveitiS (FOCUS) Initiative. Ophthalmology. 2018;125:757–73, http://dx.doi.org/10.1016/j.ophtha.2017.11.017.
- 94. Jabs DA, Nussenblatt RB, Rosenbaum JT, Standardization ofUveitis Nomenclature (SUN) Working Group. Standardization of uveitis nomenclature for reporting clinical data. Results of the First International Workshop. Am J Ophthalmol. 2005;140:509–16, http://dx.doi.org/10.1016/j.ajo.2005.03.057.
- McGhee CN, Dean S, Danesh-Meyer H. Locally administered ocular corticosteroids: benefits and risks. Drug Saf. 2002;25:33–55,

http://dx.doi.org/10.2165/00002018-200225010-00004.

- 96. McKay KM, Borkar DS, Sevgi DD, Susarla G, Papaliodis GN, Sobrin L. Comparison of modified posterior sub-tenon's vs. trans-septal triamcinolone injection for non-infectious uveitis. Ocul Immunol Inflamm. 2020;4:1–8, http://dx.doi.org/10.1080/09273948.2019.1698748.
- Charkoudian LD, Ying GS, Pujari SS, Gangaputra S, Thorne JE, Foster CS, et al. High-dose intravenous corticosteroids for ocular inflammatory diseases. Ocul Immunol Inflamm. 2012;20:91–9,

http://dx.doi.org/10.3109/09273948.2011.646382. 98. Hoes JN, Jacobs JW, Verstappen SM, Bijlsma JW, Van der

Heijden GJ. Adverse events of low- to medium-dose oral glucocorticoids in inflammatory diseases: a meta-analysis.

ARCH SOC ESP OFTALMOL. 2022; **XXX(XX)**: XXX-XXX

Ann Rheum Dis. 2009;68:1833–8, http://dx.doi.org/10.1136/ard.2008.100008.

- 99. Jabs DA. Immunosuppression for the uveitides. Ophthalmology. 2018;125:193–202, http://dx.doi.org/10.1016/j.ophtha.2017.08.007.
- 100. Lowder C, Belfort R Jr, Lightman S, Foster CS, Robinson MR, Schiffman RM, et al. Dexamethasone intravitreal implant for noninfectious intermediate or posterior uveitis. Arch Ophthalmol. 2011;129:545–53, http://dx.doi.org/10.1001/archophthalmol.2010.339.
- 101. Pouwels XGLV, Petersohn S, Carrera VH, Denniston AK, Chalker A, Raatz H, et al. Fluocinolone acetonide intravitreal

implant for treating recurrent non-infectious uveitis: an evidence review group perspective of a NICE single technology appraisal. Pharmacoeconomics. 2020;38:431–41, http://dx.doi.org/10.1007/s40273-019-00851-z.

102. Cruess AF, Zlateva G, Xu X, Soubrane G, Pauleikhoff D, Lotery A, et al. Economic burden of bilateral neovascular age-related macular degeneration: multi-country observational study. Pharmacoeconomics. 2008;26:57–73, http://dx.doi.org/10.2165/00019053-200826010-00006.