Journal of the American Heart Association

CONTEMPORARY REVIEW

Magnetic Resonance Imaging and Computed Tomography for the Noninvasive Assessment of Arterial Aging: A Review by the VascAgeNet COST Action

Elisabetta Bianchini , PhD; Mai Tone Lønnebakken, MD, PhD; Peter Wohlfahrt, MD, PhD; Senol Piskin, PhD; Dimitrios Terentes-Printzios, MD, PhD; Jordi Alastruey, PhD; Andrea Guala, PhD

ABSTRACT: Magnetic resonance imaging and computed tomography allow the characterization of arterial state and function with high confidence and thus play a key role in the understanding of arterial aging and its translation into the clinic. Decades of research into the development of innovative imaging sequences and image analysis techniques have led to the identification of a large number of potential biomarkers, some bringing improvement in basic science, others in clinical practice. Nonetheless, the complexity of some of these biomarkers and the image analysis techniques required for their computation hamper their widespread use. In this narrative review, current biomarkers related to aging of the aorta, their founding principles, the sequence, and postprocessing required, and their predictive values for cardiovascular events are summarized. For each biomarker a summary of reference values and reproducibility studies and limitations is provided. The present review, developed in the COST Action VascAgeNet, aims to guide clinicians and technical researchers in the critical understanding of the possibilities offered by these advanced imaging modalities for studying the state and function of the aorta, and their possible clinically relevant relationships with aging.

Key Words: aging ■ aorta ■ arterial stiffness ■ arteries ■ calcification

agnetic resonance imaging (MRI) and computed tomography (CT) are advanced imaging modalities providing a wide range of possibilities to study the cardiovascular system. Despite differing in many ways, both techniques allow for excellent visualization of deep arteries, thus providing a window over their structure and function. This is particularly relevant for the study of arterial aging as arterial dimensions, shape, and mechanical properties as well as the increasing presence of calcium plaques are among the most described arterial characteristics associated with age.

The present narrative review aims to firstly introduce the reader to the basics of the functioning of MRI and CT, providing the interested reader with further specialized literature. Then, in-depth descriptions of the most important quantities related to aortic aging are provided. For each potential biomarker, a brief introduction on the physical or clinical principle supporting its meaning as a descriptor of arterial state is followed by a summary of its predictive value for relevant end points. Key information on the required image characteristics and their analysis, as well as their association with age, is briefly described. Lastly, when available, reference values and reproducibility studies are reported along with a list of current limitations.

MRI AND CT FUNCTIONING

Magnetic Resonance Imaging

MRI measures the magnetic properties of tissues and its first medical application was realized in 1973. Most

Correspondence to: Andrea Guala, PhD, Hospital Universitari Vall d'Hebron, Passeig de la Vall d'Hebron, 129, 08035 Barcelona, Spain. Email: andrea.guala@ vhir.org

This manuscript was sent to Erik B. Schelbert, MD, MS, Associate Editor, for review by expert referees, editorial decision, and final disposition. For Sources of Funding and Disclosures, see page 12.

© 2023 The Authors. Published on behalf of the American Heart Association, Inc., by Wiley. This is an open access article under the terms of the Creative Commons Attribution License, which permits use, distribution and reproduction in any medium, provided the original work is properly cited. JAHA is available at: www.ahajournals.org/journal/jaha

Nonstandard Abbreviations and Acronyms

HU Hounsfield unitsPC phase contrastPWV pulse wave velocity

medical applications are focused on visualizing hydrogen nuclei, which form the majority of atoms in the body and contains a single proton that rotates (spinning). The rotation of the unpaired proton creates a magnetic moment, which is exploited to create images. The magnetic moment orientation is normally casual, but when an external static magnetic field is applied, the magnetic moment orients in a number of directions that are related to the spin number. Moreover, because of the spinning, the nuclei will "rotate" around the axis of the magnetic field originating a precession movement, whose frequency (called Larmor) is proportional to the applied field. In MRI, precession is usually created by a strong magnetic field, conventionally in the Z axis, along the long axis of the patient. Most of nuclei will precess aligned with it (the low energy state) creating a net longitudinal magnetization in the Z-axis direction. A further magnetic field is obtained by means of radiofrequency waves, creating an oscillating transversal component of the magnetization. When radiofrequency are switched off the nuclei relax back to their resting state (relaxation). The magnetic field changes associated with relaxation induce electric current in the receiving coils, providing information about proton density in specific biological tissues and thus forming the basis of the visualization of different structures. Two properties are measured: spin-lattice relaxation (T1 recovery), the return of the longitudinal component of the net magnetization vector to its original value, and spin-spin relaxation (T2 decay), the disappearance of the transverse component of the net magnetization vector. Data are collected in the Fourier (or k-) space, whose inverse transformation provides the reconstructed image. The brightness of the pixel is the amplitude of the returned signal, which represents the weighted proton density distribution, and depends on the tissue-related parameters T1 and T2.

Besides imaging structures, MRI provides blood velocity data via phase-contrast (PC) imaging: this approach exploits information about the changes in angle of moving protons that result in changes in the phase of the received signal. Two equal and opposite gradients are applied: stationary protons will not undergo phase shift, whereas mobile protons will show phase shift because their position with respect to the transmitted signal is changing. The degree of phase shift is directly related with the velocity of the mobile

protons. Hence, in the reconstruction of the received signal, only protons that are moving will contribute with a phase shift and these local phase shift values can be used to assess local velocity. PC imaging is referred to as "in-plane" when the measured velocities are directed as the image plane main axes or "through-plane" when the velocity measured is perpendicular to the image plane.

The spatial and temporal resolutions of MRI vary substantially depending on clinical needs, sequences and their setting, and limits on the duration of the acquisition and on patients' acceptance and capacity for breath-holding. Overall, most of MRI images have a spatial resolution in the order of 1 to 3 mm, while the temporal resolution is typically between 20 and 40 ms.

MRI is considered safe since it is based on non-ionizing radiofrequency waves; the absorbed radiofrequency energy increases the vibrations of tissue elements, and results in small temperature increases. Another aspect to be mentioned is the incompatibly of the technique with ferromagnetic objects. Advances in MRI technology useful for clinical applications are focused on image quality and shorter acquisition times. This can be obtained with further pulse sequences, higher gradients, and external magnetic fields, new coils geometry, and reconstruction algorithms.

The main limitation of MRI is related to its high cost, which arises from the scanner itself and the needed infrastructure and skilled technicians, resulting in limited availability. Moreover, virtually all MRI scanners are not portable. Finally, patient discomfort might occur, especially because of claustrophobia and difficulty of holding breath, while in some cases there is a need for the use of external contrast agents (materials with high magnetic susceptibility, modifying T1 and T2), whose risk of side effects should be considered. Irregular heartbeats and tachycardia also represent a problem for ECG-gated acquisitions.

Computed Tomography

CT provides images of the x-ray attenuation properties of the tissues and its first medical application was realized in the 1970s. X-rays are produced and directed by an x-ray tube, are attenuated by the patient's tissues and measured by a detector. Attenuation coefficient represents the probability of interaction between a photon and matter and differs in different tissues, this allows for the recognition of different structures. To obtain images, x-ray beams are sent through the body as single lines. The acquisition is repeated for a large number of angles and distances from the imaged part so that attenuation measurements for many points of an analyzed slice are obtained, covering the entire field of view. Depending on how x-ray beams are generated and detected, different types of scanners are available.

In axial transverse tomography (2-dimensional [2D]), the film is positioned horizontally in front of the patient and slightly below the focal plane. Both the patient and the detector rotate at the same fixed speed around a vertical axis while the x-ray source remains stationary. More recently, helical and multislice CT have been introduced, allowing for 3-dimensional (3D) and 4-dimensional (4D) imaging. For helical systems the x-ray tube rotates continuously around the patient while the patient is slowly translated through the gantry, hence describing a helical orbit with respect to the patient. In multislice CT the detector array consists of multiple detector rows, measuring several slices per rotation of the x-ray tube. CT scanners provide digital images that are based on single elements called pixels, each expressed in Hounsfield units (HU), a linear transformation of attenuation values in which 0 HU represent the radiodensity of distilled water. Contrast agents (or dyes) can be used in CT imaging when attenuation differences between tissues are too small to distinguish. They are substances with a high attenuation coefficient and can be used for intravascular (blood vessels, heart cavities) and intracavitary (kidney, bladder, etc.) applications. The spatial resolution of CT images is generally high, on the order of 0.5 to 2 mm, and depends on several factors. On the other hand, because of the intrinsic function, the temporal resolution is a critical point, being generally limited.

The main limitation of CT is that it is based on ionizing radiation and radiation doses are relatively high (for example a whole-body screening has an approximate dose of 7 mSv, comparable with the natural exposure of around 4–9 months on earth). Despite a longstanding lowering trend in radiation exposure attributable to technological improvements in the last decades, the exposure to radiation still represents a limiting factor, especially for serial assessment, and a trade-off between good images quality and low radiation dose has to be found. Moreover, contrast agents are frequently adopted, and the consequent risk of side effects should be considered. Irregular heartbeats and tachycardia also represent a problem for ECG-gated CT acquisition.

Further Reading

Further details on the functioning of MRI and CT are available in the following books:

- Suetens, P (2009). Fundamentals of Medical Imaging (2nd ed.). (Cambridge University Press).
- Barrie Smith, N and Webb, A (2010). Introduction to Medical Imaging: Physics, Engineering and Clinical Applications. (Cambridge University Press).
- Bushberg, JT; Seibert, JA; Leidholdt, EM; Boone, JM (2020). The Essential Physics of Medical Imaging (4th ed.). (Lippincott Williams & Wilkins).

- Dale, BM; Brown, MA; Semelka, RC (2015). MRI: Basic Principles and Applications. (Wiley-Blackwell).
- Mamourian, AC (2013). CT Imaging: Practical Physics, Artifacts, and Pitfalls. (Oxford University Press).
- Westbrook, C and Talbot, J (2018). MRI in Practice (5th Edition). (Wiley-Blackwell)

An overview of images collected using MRI and CT is provided in Figures 1 and 2, respectively.

BIOMARKERS OF AORTIC AGING

This section describes the most important quantities measurable by MRI or CT that are related to aging of the aorta. For each potential biomarker, a brief introduction is followed by key information about the required imaging sequences and image analysis, as well as by results from studies assessing the relationship with aging, reference values and reproducibility. We conclude the description of each quantity with a list of its limitations. For each potential biomarker, key information is summarized in the Table. Relevant descriptors of arterial aging measured in more peripheral arteries, such as the carotid and femoral arteries, are mainly studied by ultrasound, and thus fall beyond the scope of this review.

Pulse Wave Velocity

Pulse wave velocity (PWV) is the velocity of propagation of waves. As waves travel faster in a more rigid environment, PWV is widely considered to be positively related to wall stiffness. Direct assessment of PWV with imaging is performed by tracking blood velocity waveforms. Of note, given the Nyquist–Shannon sampling theorem, the temporal resolution of the velocity data put an upper limit on the capacity to quantify PWV, both in terms of length over which it is assessed as well as in the maximum value that can be quantified. Thus, PWV can be measured by MRI but not CT.

Sequences

Phase-contrast (PC) sequences are the most-used MRI sequences to quantify PWV (Figure 1, right). They may differ in terms of the number of velocity-encoding directions (one-dimensional [1D], 2D, or 3D). One-dimensional velocity encoding data are obtained by cross-sectional PC images of a single 2D slice, where the through-plane velocity is quantified. Two-dimensional velocity data are obtained in-plane (like anterior-posterior and superior-inferior velocity encoding in sagittal view),² while 3D velocity encoding (often referred to as 4D flow) allows for complete flow field description, covering all possible velocity

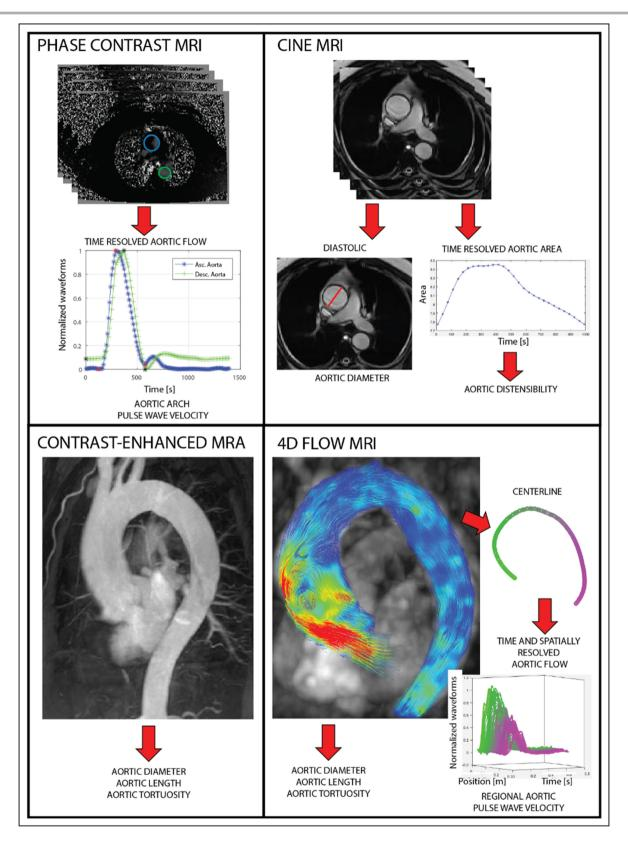

Figure 1. Phase-contrast magnetic resonance imaging with 1 velocity encoding (top left, useful to compute aortic arch pulse wave velocity), cine magnetic resonance imaging (top right, used to assess aortic diameter, distensibility and circumferential strain), contrast-enhanced magnetic resonance angiography (bottom left, useful for the quantification of aortic size and shape), and 4-dimensional flow magnetic resonance imaging (bottom right, used to quantify regional pulse wave velocity).

4D indicates 4-dimensional; MRA, magnetic resonance angiography; and MRI, magnetic resonance imaging.

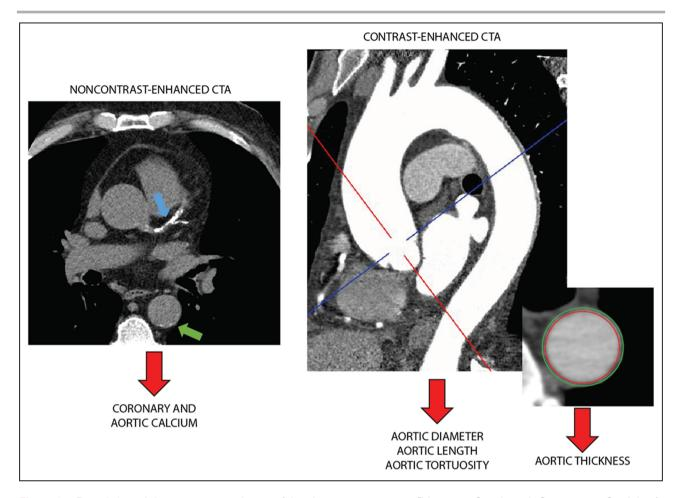

Figure 2. From left to right: coronary angiogram (showing coronary artery [blue arrow] and aortic [green arrow] calcium), contrast-enhanced computed tomography angiography (useful for the quantification of aortic size and shape), and a multiplanar reformation (useful for aortic wall assessment).

CTA indicates computed tomography angiography.

directions. An alternative to PC sequences is provided by M-mode Fourier velocity encoding, which allows for high temporal resolution, thus enabling the computation of PWV over shorter segments, but has the short-coming of requiring the vessel to be relatively straight.³

Assessment

Two quantities are needed to assess PWV: pulse wave transit time and traveled distance. Early studies used to quantify transit time by comparing velocity waveforms obtained via 1D through-plane PC at 2 locations, mainly ascending and descending aorta, frequently with 1 PC image including the 2 sections, extracting the so-called "arch PWV."2,4-6 More recently, a continuous coupling of transit time and location has gained ground because of the availability of 2- or 3D-velocity encodings over a substantial length of the aorta and demonstrated better relationship with gold-standard catheter,² possibly for being less sensitive to temporal resolution⁷ because of the large number of data points.

Several methods to compute transit time have been proposed, tested, and compared. In the early studies, 2 methods were used. The earliest being the identification of a fiducial point, generally the "foot" of the wave, ie, the beginning of flow upslope, as the time of crossing between the linear fit of most of the upslope and the late diastolic mean velocity. This method suffers more from the limited temporal resolution, which often represents a limit in the assessment of PWV, compared with frequency domain methods.⁵ Other technique for fiducial point detection makes use of first or second temporal derivatives of the waveform. Another method for transit time assessment compares 2 entire waveforms and identify the time shift that results in the best correlation between them^{4,8} or their Fourier transforms.^{7,9} More recently, methods comparing the systolic upslope via temporal shift, 4,6 group-delay9 or Wavelet analysis⁵ have gained ground. These methods offer the advantage of avoiding diastolic flow variability (a characteristic that affects methods that compare the entire waveforms) while making the most of the systolic

Summary of Clinical Evidence, Imaging Technique and Analysis, Reproducibility, and Reference Values

Table.

Children Reference value Yes res Yes 9 2 2 9 ž Adults Yes res res res 2 2 9 9 No (circumferential) No (longitudinal) Scan-rescan Yes (es res (es (es (es ŕes Yes (circumferential) Yes (longitudinal) Inter-obs. Yes /es (es Yes /es (es /es Yes (circumferential) Yes (longitudinal) Reproducibility Intra-obs. Yes Yes Yes Yes Yes res Yes (circumferential) Established image No (longitudinal) analysis res res 9 r⁄es Yes r/es 2 resolved (see text) resolved (see text) Phase-contrast in 1 or 3 directions noncontrast CT (specific setting) Many 2D or 3D Many 2D or 3D Many 2D or 3D Many 2D or 3D ECG-gated Many time-Sequence Many time-(see text) (see text) (see text) (see text) Calcification Stiffness Stiffness Stiffness **Target** Shape Size Size technique CT, MRI MR MR CT, MRI MR CT, MRI NE. Д, C, L \Box cardiovascular Untested Untested Untested Untested events Yes res Yes res % Wall thickness, calcium score velocity, m/s ШШ Aortic strain, Distensibility Pulse wave **Tortuosity** Coronary Diameter, Length, mm

2D indicates 2-dimensional; 3D, 3-dimensional; CT, computed tomography; and MRI, magnetic resonance imaging

propagation (as opposed to a single point, as it is done in methods relying on a fiducial point).

Propagation distance can be measured by means of a stack of 2D images or by 3D angiograms, normally via the computation of aortic centerline without substantial impact on PWV values^{4,10} (see below). Gating may play a role, since proximal aorta length in diastole is lower than in systole attributable to aortic root motion.^{10,11}

Association With Age and Reference Values

Several studies identified a progressive increase in MRI-derived PWV with age. 4-7,12-18 This was mainly obtained by 2D PC with through-plane velocity encoding 4-6,12,13,16 but also regionally by 4D-flow. 7,12,14,15,17,19-21 Regarding transit time estimation techniques, PWV via upslope analysis in frequency domain was reported to provide the best association with age, 5,19 followed by whole-waveform techniques, 4,5,19 and further by fiducial point techniques. 4 The extent of aorta stiffening with aging differs markedly between individual segments 7,12,13,22 and could be partially the result of the tendency for blood pressure to rise with age. Age- and sex-related normative values of thoracic aorta PWV for children, 23 adolescents, 23 and adults 14,24 are available.

Accuracy and Reproducibility

Accuracy of MRI-derived PWV was reported by comparison with values invasively assessed by pressure catheters in humans and phantoms. Grotenhuis et al reported good agreement between invasive PWV and values obtained with 2D PC images with a temporal resolution of 6 to 10 ms and foot-to-foot transit time in the aortic arch and descending aorta.²⁵ Westenberg et al obtained good correlations between invasive values and PWV obtained by both in-plane and throughplane PC imaging with temporal resolution of 9 and 10 ms, respectively, with the former outperforming the latter.² Four-dimensional flow-derived PWV was highly correlated to Peterson elastic modulus in humans²⁶ and in a human tissue-mimicking phantom²⁷ with temporal resolutions of 25 and 20 ms, respectively. Marked correlation was also reported between PWV obtained by Fourier-velocity encoding at a temporal resolution of 3.5 ms and invasive data in the descending aorta²² and in a tissue-mimicking phantom.³

Many studies tested intra- and inter-observer reproducibility and mostly reported good-to-excellent results. Reproducibility tests are available for Fourier-encoded data, 3,22 2D PC with both in- and throughplane velocity encoding 2,4,8,9,13,25,28 and for 4D flow. 14,19,20,29 Scan-rescan (ie, test-retest, inter-scan) reproducibility was good or moderate by 2D PC, 13,28 4D flow 20 and Fourier-encoded data. 22 Notably, the

impact of the accuracy and reproducibility of traveling distance on the obtained PWV was reported to be limited.¹⁰

However, different sequences and strategies may not be comparable. Several studies showed similar PWV values comparing different techniques for transit time computation, 8,15,29 with the exception of using peak velocity as fiducial point, which should be avoided. 15 In a small study, comparing the whole waveform resulted in lower values compared with limiting the analysis to the sole upslope. Furthermore, 2D PC with in-versus through-plane velocity encoding resulted in similar absolute values, but the latter was more reproducible^{2,8} and in better agreement with invasive data.² Several studies confirmed that a strategy where waveforms are extracted at many locations over a continuous domain may be preferred because of the (1) large number of extracted waveforms reduce the impact of noise^{2,7,30} and the (2) intimately shared absolute temporal reference given by a unique gating.¹⁵ Such a strategy was shown to be less influenced by temporal resolution.¹⁹ Similarly, techniques that exploit the upslope in the frequency domain may be less sensitive to temporal resolution compared with single fiducial point or time analysis of the whole upslope, resulting in improved reproducibility^{5,9,19} and correlation with age.⁵

Predictive Value

PWV measured over the aortic arch has been shown to be a significant predictor of cardiovascular events among middle-aged individuals free from overt cardiovascular disease³¹ and of nonfatal extracardiac cardiovascular events in subjects without cardiovascular disease.³² Notably, these studies tested the prognostic value in multivariable models, including blood pressure.

Limitations

The limited availability of commercial software, possibly because of a lack of consensus on the best technique for transit time computation, and the time-consuming postprocessing have limited the widespread use of PWV computed by MRI. Fully automatic solutions have been recently developed and may increase the use of PWV by MRI,33 while a growing number of commercial software include computer-guided tools for PWV measure. Moreover, certain sequences, such as in-plane 2D PC and 4D flow, still require substantial time to be acquired. This is particularly relevant as a compromise is needed between acquisition duration (and therefore cost and patient discomfort) and temporal resolution: a shorter acquisition duration results in lower temporal resolution, in turn precluding the assessment of PWV over short segments or in patients with particularly stiff arteries. Finally, more studies are needed to compare the predictive value of PWV obtained with different transit time assessment methods.

Diameter, Thickness, Length, and Tortuosity

MRI and CT permit the visualization of deep vascular structures (Figures 1 and 2). As most of vasculature is composed by tubular segments, their main geometrical characteristics are diameter, wall thickness, length, and tortuosity. Tortuosity is a measure of vessel straightness computed as ratio of the centerline length to straight distance between ends. A larger value implies that the region of the aorta between inlet and outlet is less straight. The versatility of both MRI and CT and their high spatial resolution allow for the assessment of most large- and middle-size vessels. However, the present review will primarily focus on the aorta.

Sequences

The sole, basic requirement for an MRI or CT sequence to be used for geometrical assessment is the delineation of the boundaries of the aorta. Consequently, a wide range of sequences are used. A key characteristic of the sequence is the number of spatial dimensions: 2D sequences allow for the assessment of a limited number of characteristics, such as diameter if they are acquired perpendicular to the vessel, and length if they cover the longitudinal section of a predominantly straight segment, but they are faster to acquire. Conversely, 3D sequences can be reformatted along any direction, providing virtually any perspective.

Regarding MRI, at least historically, 3D sequences required the administration of external contrast agent, such as gadolinium, which permits detailed 3D angiogram.³⁴ As administration of gadolinium contrast is associated with certain risks, it is costly and acquisitions are often non-gated, other sequences have been proposed. This is the case of 3D balanced steady-state free precession, true fast imaging with steady-state precession, and balanced fast-field echo sequences, all offering high signal-to-noise ratio and good contrast. Other sequences, like time-of-flight and phasecontrast enhanced angiography, rely on blood flow within the vessel to improve contrast. ECG and respiratory gating improve image quality, especially in region with substantial movement, such as the aortic root.³⁴ For wall thickness assessment, classic spatial resolution of MRI is about half of the aortic wall thickness, being therefore susceptible to partial volume effects. However, it is worth noting that certain sequences, such as black-blood spin echo T1- or T2-weighted ECG gated acquisitions, provide sharp contrast between wall and blood and thus allow for wall thickness assessment.35,36

Both contrast-enhanced and noncontrast CT images provide excellent spatial resolution for geometric assessment of large and small arteries and can thus be used to assess diameter, length and tortuosity. 37,38 Conversely, contrast enhancement is required for wall thickness assessment. 39,40

Assessment

The assessment of aortic structure is most often obtained manually or semiautomatically. For all geometrical parameters, the identification of the location of measurement is fundamental. To this aim, anatomical landmarks should be used.³⁴

Regarding diameter on 3D images, it should be measured at standardized levels determined by anatomical landmarks after double-oblique multiplanar reformatting, taking care of obtaining an analysis plane perpendicular to artery main axis, possibly via the computation of vessel centerline.³⁴ Both, inner (lumen) or outer (external vessel wall) diameter may be measured.³⁴ Semiautomatic methods based on segmentation and 3D centerline analysis can be used.⁴¹ If 2D images are used, they need to be acquired perpendicular to the vessel.

As the aorta is not straight, centerline computation is fundamental for the assessment of length and tortuosity and should be obtained automatically after wall and inlet and outlet boundaries are defined, a task often requiring manual determination. Arterial length is then measured as the centerline distance between inlet and outlet boundaries points. Once intra-arterial length is computed, its length can be divided by the straight distance between boundaries to obtain tortuosity. For aortic length assessment by MRI, a stack of 2D sagittal oblique planes as well as in 3D balanced steady-state free precession or contract-enhanced MRI angiography sequences can be used. Both contrast- and noncontrast-enhanced CT images can be used to assess arterial length.

Contrast-enhanced CT angiography images can be used to measure aortic wall thickness, either directly or measuring internal and external aortic diameters. In most of studies, aortic wall thickness by MRI is measured manually, with several measures along the circumference averaged, 17,35,36 either directly 17,35,36 or via the measurement of inner and outer diameter.

Association With Age and Reference Values

Aortic diameter increases with age as reported by MRI^{13,44} and CT^{38,45,46} and is larger in men compared with women. The effect of aging on aorta dilatation is heterogeneous, being higher in the ascending compared with the abdominal aorta. Age, sex, and body surface area dependent reference values for aortic diameter determined by CT^{46,47} as well as by MRI⁴⁸ have

been reported. Aorta length increases heterogeneously^{16,49} with age as quantified by CT^{38,50} and MRI.^{13,49} The tortuosity of the descending aorta,^{37,51} but not of the aortic arch,⁵² increases with aging. Contrasting results have been reported about eventual sex differences in descending aorta tortuosity.^{37,51} Aortic wall thickness increases with age,^{17,35,36,40,43} and it is larger in men compared with women.^{35,36,40,43} Both absolute wall thickness and the extent of its age-dependence vary on the aortic segment analyzed.^{40,43}

Accuracy and Reproducibility

The reproducibility of aortic diameter measurements using many MRI sequences, such as 2D and 3D cardiacgated SSFP sequence, contrast-enhanced magnetic resonance angiography and T2 black-blood, is good to excellent. Among MRI sequences, the 3D-navigated, cardiac-gated SSFP sequence was suggested as the most accurate and reproducible for diameters measurement. The reproducibility of aortic diameter measurements on contrast-enhanced CT after multiplanar reconstruction is excellent. Similar performances were obtained with semiautomatic techniques based on the generation of centerline, while ECG gating, by eliminating motion artifacts and variability in diameter changes related to heart cycle, improves measurements.

Aortic length assessment by MRI^{10,25,54} and CT⁵⁴ has been shown to be reproducible, a characteristic that should reflect in similar reproducibility for tortuosity. Indeed, descending aorta³⁷ tortuosity assessment was found to be reproducible. Sequences such as black-blood spin echo T1- or T2-weighted ECG gated acquisitions allow for reproducible aortic wall thickness measure, with excellent intraobserver agreement³⁵ and good-to-moderate¹⁷ and excellent³⁶ interobserver agreement. Semiautomated measurement of aortic thickness on contrast-enhanced CT angiography images showed excellent comparison with ex vivo specimens.³⁹

Predictive Value

Aortic diameter has an independent prognostic value in the general population. 56-58 While aortic length 54 and tortuosity 59 might hold predicting value for aortic adverse events, prospective studies testing their predictive value for cardiovascular diseases are missing. To the best of the authors' knowledge, studies assessing the predictive value of aortic wall thickness for cardiovascular diseases are lacking.

Limitations

One of the main limitations of geometry assessment in the vasculature is the poor standardization of the location of measurement, limiting the comparisons between studies, the availability of reference values and thus the generation of a solid background for further studies. Fully automatic techniques are likely to improve the workflow, improving standardization, reproducibility, and reduce the required time and expertise. 33,41

Strain and Distensibility

Another main approach for the assessment of aortic stiffness relies on the quantification of the cycling deformation (strain) of the aortic wall because of pressure pulse or left-ventricular shortening. Most of studies computed deformation measures from MRI (Figure 1), while only few from CT images^{50,60,61} Aortic distensibility, the most used potential biomarker in this category, exploits the existence of change in stress (pulse pressure) and quantifies the corresponding circumferential deformation. It is computed as the relative change in cross-sectional area or diameter during the cardiac cycle divided by the local pulse pressure, and it is inversely related to aortic stiffness and PWV.4 By MRI, it is mostly computed in the mid-ascending and descending thoracic aorta. Aortic stiffness index is another parameter built from the same theory, which differs from distensibility only for the logarithmic transformation of pressure, while circumferential strain, ie, the numerator of distensibility equation, is also often reported. Commonly, brachial pulse pressure instead of local pressure is adopted, introducing substantial errors.⁶² The error introduced by the incorrect estimation of local pulse pressure in the computation of distensibility and stiffness index remains to be established. In the last years there has been a growing interest in the assessment of longitudinal strain, 11,50,63 especially in the proximal aorta. 11,63 where the left-ventricle shortening forces aortic elongation. In both circumferential and longitudinal stain, a major concern is the absence of an accurate assessment of the intensity of the stress driving deformation.

Sequences

Distensibility, stiffness index and circumferential strain are mostly assessed on 2D SSFP or gradient echo "cine" (ie time-resolved) MRI, with comparable results, 64 and rarely by modulus images of PC MRI, which provide poorer delineation of aortic boundaries. Longitudinal deformation is mainly quantified in the proximal aorta by means of one or several cine MRI images. Advances in 3D time-resolved SSFP sequences are likely to allow 3 and 4D assessment of arterial strain. In CT, time-resolved images can be obtained by retrospective ECG gating. 60,61

Assessment

The assessment of arterial deformation is based either on manual segmentation or on feature tracking

techniques, ie, image registration based on algorithms developed in the field of computer vision. For the computation of distensibility and stiffness index, changes in cross-sectional area through the cardiac cycle are evaluated, with increased reproducibility with semi-automatic methods compared with manual ones. ⁶⁴ Conversely, several different methods to compute longitudinal deformation of the aorta have been reported. They all included cine MRI images of the proximal aorta, but they may include one view and compute local deformation or multiple perspectives and refer to anatomical landmark to quantify deformation. ¹¹ Conversely, longitudinal strain in the descending aorta by CT can be obtained assessing length at systole and diastole. ⁵⁰

Association With Age and Reference Values

Aortic distensibility is inversely related to age in children and adolescents²³ and in adults, 6,35,50,61,64-67 with differences with respect to sex, ^{23,65,67} especially in the proximal aorta. ⁶⁶ Lower values were reported in the descending compared with the ascending aorta. ⁶⁴ Age- and sex-specific reference values for aortic distensibility in children and young adults have been reported in the ascending and descending aorta. ²³ Aortic circumferential strain also decreases with age. ^{50,68} Furthermore, longitudinal strain of the descending aorta decreases with age, ⁵⁰ but no data about other regions have been reported. Longitudinal strain of the proximal aorta is larger in women than in men. ⁶³

Accuracy and Reproducibility

Biomarkers of longitudinal and circumferential deformation have been shown to be inversely related to PWV.6,14,63,66,67 By MRI, intra- and interobserver reproducibility were acceptable²⁸ or high, 63,64,66 and scanrescan acceptable²⁸ for distensibility in the thoracic aorta as well as for longitudinal deformation of the proximal aorta.¹¹ Given the similarity in assessment, these results should translate to circumferential strain assessment as well. Despite resulting in similar values, inter-observer reproducibility was higher when circumferential strain was assessed on cine compared with PC images.⁶⁴ Minor influence of image spatial and temporal resolution on circumferential strain values was reported.⁶⁴ Descending aorta distensibility by CT was reported reproducible.^{60,61}

Predictive Value

Ascending aorta distensibility predicts all-cause mortality, ⁶⁹ hard cardiovascular events ⁶⁹ and nonfatal cardiac events ³² in individuals without cardiovascular disease.

Limitations

The main practical limitations for distensibility and stiffness index relate to the poor correlation between acting forces (local pulse pressure) and the peripheral pulse pressure usually used for their assessment, while for strain measures it is the disregard of stress state. Moreover, despite substantial interaction shown between longitudinal and circumferential deformation in the proximal aorta, amakers of circumferential stiffness are not often corrected for longitudinal deformation. Newer, 3D time-resolved MRI or CT data are expected to allow automatic calculation of 3D deformation. The major drawback of time-resolved CT is radiation exposure to patients.

Calcium

Arterial calcification is a hallmark of arterial aging. Progressive deposits of calcium minerals in major arteries is associated with arterial stiffness, impaired hemodynamics, cardiovascular events, and mortality.71,72 Arterial calcification is a systemic process that may be distributed to multiple vascular territories, with correlations between the extent of calcification in different vascular territories, including the aorta.71-75 CT is highly sensitive in detecting calcium and thus is the preferred imaging technique (Figure 2). Calcium can also be detected by MRI but low spatial resolution, prolonged acquisition time, and motion artifacts limit its use. Currently, coronary artery calcium (CAC) scoring by CT is recommended by clinical guidelines and widely used in clinical practice for cardiovascular risk assessment, while the assessment of calcification in other arteries is less established.^{76,77}

Imaging Protocol

Currently, CAC scoring is performed following a standardized protocol using multidetector CT scanners with electrocardiographic triggered data acquisition in diastole. A standardized tube voltage of 120 KVp, slice thickness of 3mm and image matrix of 512×512 are selected, and the scan length is limited to the coverage of the heart, from the midlevel of the left pulmonary artery down to the diaphragm, during inspiratory breath hold. This protocol does not include in the field of view the aortic arch and the abdominal aorta, the aortic sites with the highest prevalence of calcium, 71,74,75 being therefore, suboptimal for the quantification of aortic calcium. Further technological development including high-pitch, selective attenuation, reconstruction algorithms, as well as motion correction have contributed to improve temporal resolution, reduce artifacts, and radiation doses.

Assessment

Semiautomatic CAC scoring is performed on axial slices of noncontrast or virtual noncontrast cardiac CT

images. Calcification is identified as areas of attenuation >130 HU. Only contiguous pixels or voxels with area ≥1 mm²/mm³ or ≥3 adjacent pixels or voxels are counted as lesions to reduce the influence of image noise.⁷⁸ CAC scoring is based on quantification of calcium load by different scoring algorithms:

- Agatston score: The weighted sum of lesions area with a density >130 HU, multiplied by a density weighting factor that is derived from the maximal CT attenuation within a given calcified lesion (130–199 HU: factor 1, 200–299 HU: factor 2, 300–399 HU: factor 3 and >400 HU: factor 4).
- 2. Calcium volume score: Calculated by multiplying the number of voxels with calcification by the volume of each voxel to quantify calcium volume.
- 3. Relative calcium mass score: Calculated by multiplying the mean attenuation by the plaque volume in each image.

Conversely, a standard assessment of aortic calcification has not been established. The Agatston score is often used, but established strata developed for CAC are unlikely to be directly applicable to aortic calcium assessment.

Association With Age and Reference Values

The prevalence of coronary and aortic calcium increases with age, and varies with sex and ethnicity. 71-73,79 Age-, sex- and race-specific reference percentiles for the CAC Agatston score in different populations have been reported 76,80,81 and suggested as a tool to calculate arterial age. Reference values from large populations are not available for other CAC scores nor for aortic calcium.

Accuracy and Reproducibility

The accuracy of CAC score in detecting coronary artery disease is high, in particular the negative predictive value, "zero calcium score", is accurate. Inter- and intraobserver reproducibility is excellent for all CAC scores. The correlation between the different CAC scoring algorithms is excellent. However, the CAC Agatston score is highly dependent on the scan protocol, scanner setting and attenuation threshold, while calcium volume score and the relative calcium mass score has proven to be more robust and reproducible methods. The score is detected as the score in detection of the scan protocol in the score and the relative calcium mass score has proven to be more robust and reproducible methods.

Predictive Value

CAC score is a marker of coronary atherosclerosis and associated with cardiovascular events and

mortality. CAC score identifies subclinical coronary artery disease and improve cardiovascular risk assessment in asymptomatic subjects, in particular in low- to intermediate-risk and in women.^{72,75,85,86} Furthermore, asymptomatic subjects with a CAC score of zero have an excellent prognosis.^{75,87} On the other hand, aortic calcification showed no or minimal independent prognostic value for hard cardiovascular events in several primary prevention cohorts when the aortic arch and abdominal aorta were excluded from the analysis.^{72,75} Conversely, when the aortic arch or the abdominal aorta were analyzed, calcium was associated with all-cause or cardiovascular mortality.^{71,75,88}

Limitations

Overall, calcium evaluation is a reliable, noninvasive technique with a low risk of complications and high prognostic value. However, some characteristics and technical challenges may influence its clinical value. First, calcium assessment is associated with radiation exposure. However, the radiation dose, monitored by doselength-product and effective radiation dose are low. typically <1.5 mSv for CAC, and larger for the larger field of view needed for aortic assessment. Second, CAC score, and likely aortic calcium metrics, is depending on machine settings, including tube voltage and timing of the triggered image acquisition in the cardiac cycle. Furthermore, beam hardening, partial volume effect and motion artifacts may interfere with calcium quantification. Third, the Agatston score assumes higher weighting at increasing calcium density, and fails to account for regional distribution, number and size of lesions, as well as calcification in other vascular territories.

POSITRON EMISSION TOMOGRAPHY: A RELATED IMAGING TECHNIQUE

Combined with CT or MRI, positron emission tomography (PET) imaging permits the assessment of large arteries inflammation89 mainly by evaluating ¹⁸F-fluorodeoxyglucose standardized uptake values (SUVs). SUV represents ¹⁸F-fluorodeoxyglucose activity adjusted for dose, corrected for decay, and divided by body weight. To correct for background ¹⁸F-fluorodeoxyglucose, whole artery SUV is either subtracted or divided (target to background ratio) by background SUV obtained from venous or remote arterial blood. ¹⁸F-fluorodeoxyglucose SUV increases with age, 90 predicts cardiovascular vents 89,91 and shows promise as a therapeutic target. 92 Reference values have been reported.93 Nonetheless, the absence of standard in image acquisition and postprocessing pose challenges in obtaining comparable results among studies.

OTHER POSSIBLE BIOMARKERS

MRI. CT. and PET allow for the assessment of other possible descriptors of aortic aging that were not included in the main list because they were either less established or because of the lack of prospective studies testing their prognostic value. Several other geometrical descriptors have been studied in the aorta. Aortic arch width, commonly defined as the distance between the ascending and descending aorta at the level of the pulmonary artery bifurcation, increases with age, 16,94 showed independent predictive values for cardiovascular events in the general population and its evaluation from cine MRI showed excellent reproducibility.95 Along with curvature, a geometrical description of local bending computed from local spatial derivatives of the centerline, they may become an important parameter to assess local arterial aging. 16,94 Beyond geometrical descriptors, comprehensive hemodynamic data such as those obtained by 4D flow MRI informed about the impact of aging on specific flow features.²¹ such as wall shear stress, which drives aortic remodeling and wall degeneration. 96,97 Moreover, a characterization of abdominal aorta stiffness able to capture aging can be achieved by MRI elastography. 18 Furthermore, aortic calcification is prevalent in middle-aged general population⁷⁹ and its assessment demonstrated strong, independent predictive value for incident cardiovascular events. 73,77 Regarding PET, the use of 18F-sodium fluoride as radiotracer can identify aortic microcalcifications, a possible precursor of calcific plaque. 98

PERSPECTIVE

Standardization, fundamental to build upon prior works, requires a compromise between continuous developments and improvements and the need for large scale, independent studies using the same setting and protocol. In this context, improvements in acquisition and reconstruction, and the automatization of certain tasks, such as segmentation⁹⁹ and geometrical characterization,¹⁰⁰ promise to reduce costs and improve image quality, resolution, and observer variability from the assessment process, which play a key role for further use of these imaging techniques in everyday clinical practice.

CONCLUSIONS

MRI, CT, and PET provide detailed information on the status of deep arteries, both in terms of structural characteristics, such as dilation, calcification, elongation and tortuosity, and functional capacities, such as the pressure buffering function attributable to the distensibility of systemic arteries. Despite sharing common limitations, mainly cost and standardization, their use is growing

and with it the knowledge of key pathophysiological processes involved in arterial aging and their clinical value as predictors of adverse cardiovascular events.

ARTICLE INFORMATION

Affiliations

Institute of Clinical Physiology, CNR, Pisa, Italy (E.B.); Department of Clinical Science, University of Bergen, Bergen, Norway (M.T.L.); Department of Heart Disease, Haukeland University Hospital, Bergen, Norway (M.T.L.); Department of Preventive Cardiology, Institute for Clinical and Experimental Medicine, Prague, Czech Republic (P.W.); Centre for Cardiovascular Prevention, Charles University Medical School I and Thomayer Hospital, Prague, Czech Republic (P.W.); Department of Medicine II, Charles University in Prague, First Faculty of Medicine, Prague, Czech Republic (P.W.); Department of Mechanical Engineering, Faculty of Engineering and Natural Sciences (S.P.) and Modeling, Simulation and Extended Reality Laboratory (S.P.), Istinye University, Istanbul, TurkeyFirst Department of Cardiology, Hippokration Hospital, Athens Medical School, National and Kapodistrian University of Athens, Greece (D.T.); School of Biomedical Engineering and Imaging Sciences, King's College London, London, UK (J.A.); Vall d'Hebron Institut de Recerca (VHIR), Barcelona, Spain (A.G.); and CIBER-CV, Instituto de Salud Carlos III, Madrid, Spain (A.G.).

Sources of Funding

This article is based upon work from COST Action CA18216 VascAgeNet, supported by COST (European Cooperation in Science and Technology, www.cost.eu). A. Guala has received funding from Spanish Ministry of Science, Innovation and Universities (IJC2018-037349-I) and from "la Caixa" Foundation (LCF/BQ/PR22/11920008). S. Piskin has received funding from the European Research Executive Agency, Marie-Sklodowska Curie Actions-Global Individual Fellowship (101038096), and from Istinye University, Scientific Research Projects project (2019B1), P. Wohlfahrt's work was supported by the Ministry of Health of the Czech Republic, grant no. NV 19-09-00125. J. Alastruey was supported by the British Heart Foundation under Grant PG/15/104/31913, the Wellcome Engineering and Physical Sciences Research Council Centre for Medical Engineering at King's College London under Grant WT 203148/Z/16/Z, and the UK Department of Health through the National Institute for Health Research Cardiovascular MedTech Co-Operative at Guy's and St Thomas' National Health Service Foundation Trust under grant MIC-2016-019.

Disclosures

Elisabetta Bianchini is cofounder of Quipu srl (Pisa, Italy), a spin-off company of the Italian National Research Council and the University of Pisa. The remaining authors have no disclosures to report.

REFERENCES

- Climie RE, Alastruey J, Mayer C, Schwarz A, Laucyte-Cibulskiene A, Voicehovska J, Bianchini E, Bruno RM, Charlton P, Grillo A, et al. Vascular ageing—moving from bench towards bedside. *Eur J Prev Cardiol*. 2023. doi: 10.1093/eurjpc/zwad028
- Westenberg JJM, De Roos A, Grotenhuis HB, Steendijk P, Hendriksen D, Van Den Boogaard PJ, Van Der Geest RJ, Bax JJ, Jukema JW, et al. Improved aortic pulse wave velocity assessment from multislice twodirectional in-plane velocity-encoded magnetic resonance imaging. J Magn Reson Imaging. 2010;32:1086–1094. doi: 10.1002/jmri.22359
- Taviani V, Patterson AJ, Graves MJ, Hardy CJ, Worters P, Sutcliffe MPF, Gillard JH. Accuracy and repeatability of fourier velocity encoded M-mode and two-dimensional cine phase contrast for pulse wave velocity measurement in the descending aorta. J Magn Reson Imaging. 2010;31:1185–1194. doi: 10.1002/jmri.22143
- Dogui A, Redheuil A, Lefort M, Decesare A, Kachenoura N, Herment A, Mousseaux E. Measurement of aortic arch pulse wave velocity in cardiovascular MR: comparison of transit time estimators and description of a new approach. *J Magn Reson Imaging*. 2011;33:1321–1329. doi: 10.1002/jmri.22570
- Bargiotas I, Mousseaux E, Yu W, Venkatesh BA, Bollache E, De Cesare A, Lima JAC, Redheuil A, Kachenoura N. Estimation of aortic pulse wave transit time in cardiovascular magnetic resonance using

- complex wavelet cross-spectrum analysis. *J Cardiovasc Magn Reson*. 2015;17:1–11. doi: 10.1186/s12968-015-0164-7
- Redheuil A, Yu W-C, Wu CO, Mousseaux E, de Cesare A, Yan R, Kachenoura N, Bluemke D, Lima JAC. Reduced ascending aortic strain and distensibility: earliest manifestations of vascular aging in humans. *Hypertension*. 2010;55:319–326. doi: 10.1161/ HYPERTENSIONAHA.109.141275
- Dyverfeldt P, Ebbers T, Länne T. Pulse wave velocity with 4D flow MRI: systematic differences and age-related regional vascular stiffness. Magn Reson Imaging. 2014;32:1266–1271. doi: 10.1016/j. mri.2014.08.021
- Fielden SW, Fornwalt BK, Jerosch-herold M, Eisner RL, Stillman AE, Oshinski JN. A new method for the determination of aortic pulse wave velocity using cross-correlation on 2D PCMR velocity data. *J Magn Reson Imaging*. 2008;27:1382–1387. doi: 10.1002/jmri.21387
- Meloni A, Zymeski H, Pepe A, Lombardi M, Wood JC. Robust estimation of pulse wave transit time using group delay. *J Magn Reson Imaging*. 2014;39:550–558. doi: 10.1002/jmri.24207
- Van Engelen A, Silva Vieira M, Rafiq I, Cecelja M, Schneider T, De Bliek H, Figueroa CA, Hussain T, Botnar RM, Alastruey J. Aortic length measurements for pulse wave velocity calculation: manual 2D vs automated 3D centreline extraction. *J Cardiovasc Magn Reson*. 2017;19:1– 13. doi: 10.1186/s12968-017-0341-y
- Guala A, Teixido-Tura G, Rodriguez-Palomares JF, Ruiz-Muñoz A, Dux-Santoy L, Villalva N, Granato C, Galian-Gay L, Gutiérrez L, González-Alujas T, et al. Proximal aorta longitudinal strain predicts aortic root dilation rate and aortic events in Marfan syndrome. Eur Heart J. 2019;40:2047–2055. doi: 10.1093/eurheartj/ehz191
- Soulat G, Gencer U, Kachenoura N, Villemain O, Messas E, Boutouyrie P, Laurent S, Mousseaux E. Changes in segmental pulse wave velocity of the thoracic aorta with age and left ventricular remodelling. An MRI 4D flow study. J Hypertens. 2019;38:118–126. doi: 10.1097/HJH.00000000000002224
- Hickson SS, Butlin M, Graves MJ, Taviani V, Avolio AP, McEniery CM, Wilkinson IB. The relationship of age with regional aortic stiffness and diameter. J Am Coll Cardiol Imaging. 2010;3:1247–1255. doi: 10.1016/j. jcmg.2010.09.016
- Harloff A, Mirzaee H, Lodemann T, Hagenlocher P, Wehrum T, Stuplich J, Hennemuth A, Hennig J, Grundmann S, Vach W. Determination of aortic stiffness using 4D flow cardiovascular magnetic resonance—a population-based study. *J Cardiovasc Magn Reson*. 2018;20:43. doi: 10.1186/s12968-018-0461-z
- Markl M, Wallis W, Brendecke S, Simon J, Frydrychowicz A, Harloff A. Estimation of global aortic pulse wave velocity by flow-sensitive 4D MRI. Magn Reson Med. 2010;63:1575–1582. doi: 10.1002/mrm.22353
- Redheuil A, Yu WC, Mousseaux E, Harouni AA, Kachenoura N, Wu CO, Bluemke D, Lima JAC. Age-related changes in aortic arch geometry: relationship with proximal aortic function and left ventricular mass and remodeling. J Am Coll Cardiol. 2011;58:1262–1270. doi: 10.1016/j.jacc.2011.06.012
- Jarvis K, Soulat G, Scott M, Vali A, Pathrose A, Syed AA, Kinno M, Prabhakaran S, Collins JD, Markl M. Investigation of Aortic Wall thickness, stiffness and flow reversal in patients with cryptogenic stroke: a 4D flow MRI study. *J Magn Reson Imaging*. 2021;53:942–952. doi: 10.1002/jmri.27345
- Damughatla AR, Raterman B, Sharkey-Toppen T, Jin N, Simonetti OP, White RD, Kolipaka A. Quantification of aortic stiffness using MR elastography and its comparison to MRI-based pulse wave velocity. J Magn Reson Imaging. 2015;41:44–51. doi: 10.1002/jmri.24506
- Houriez-Gombaud-Saintonge S, Mousseaux E, Bargiotas I, De Cesare A, Dietenbeck T, Bouaou K, Redheuil A, Soulat G, Giron A, Gencer U, et al. Comparison of different methods for the estimation of aortic pulse wave velocity from 4D flow cardiovascular magnetic resonance. *J Cardiovasc Magn Reson*. 2019;21:1–13. doi: 10.1186/ s12968-019-0584-x
- Markl M, Wallis W, Strecker C, Gladstone BP, Vach W, Harloff A. Analysis of pulse wave velocity in the thoracic aorta by flow-sensitive four-dimensional MRI: reproducibility and correlation with characteristics in patients with aortic atherosclerosis. *J Magn Reson Imaging*. 2012;35:1162–1168. doi: 10.1002/jmri.22856
- Jarvis K, Scott MB, Soulat G, Elbaz M, Barker AJ, Carr JC, Markl M, Ragin A. Aortic pulse wave velocity evaluated by 4D flow MRI across the adult lifespan. *J Magn Reson Imaging*. 2022;56:464–473. doi: 10.1002/jmri.28045

- Taviani V, Hickson SS, Hardy CJ, McEniery CM, Patterson AJ, Gillard JH, Wilkinson IB, Graves MJ. Age-related changes of regional pulse wave velocity in the descending aorta using Fourier velocity encoded M-mode. *Magn Reson Med.* 2011;65:261–268. doi: 10.1002/ mrm 22590
- Voges I, Jerosch-Herold M, Hedderich J, Pardun E, Hart C, Gabbert DD, Hansen JH, Petko C, Kramer H-H, Rickers C. Normal values of aortic dimensions, distensibility, and pulse wave velocity in children and young adults: a cross-sectional study. *J Cardiovasc Magn Reson*. 2012;14:77. doi: 10.1186/1532-429X-14-77
- van Hout MJ, Dekkers IA, Westenberg JJM, Schalij MJ, Widya RL, de Mutsert R, Rosendaal FR, de Roos A, Jukema JW, Scholte AJ, et al. Normal and reference values for cardiovascular magnetic resonance-based pulse wave velocity in the middle-aged general population. *J Cardiovasc Magn Reson*. 2021;23:1–10. doi: 10.1186/ s12968-021-00739-y
- Grotenhuis HB, Westenberg JJM, Steendijk P, Van Der Geest RJ, Ottenkamp J, Bax JJ, Jukema JW, De Roos A. Validation and reproducibility of aortic pulse wave velocity as assessed with velocityencoded MRI. J Magn Reson Imaging. 2009;30:521–526. doi: 10.1002/jmri.21886
- Ruiz-Muñoz A, Guala A, Cilla M, Martínez M, Dux-Santoy L, Teixidó-Turà G, Garrido-Oliver J, Galian L, Sao-Aviles A, Evangelista A, et al. Aortic stiffness descriptors by cardiac magnetic resonance are correlated with mechanical testing of ex-vivo aortic aneurysms specimens. Cardiovas Res. 2022;118:ii32. doi: 10.1093/cvr/cvac157.101
- Ruesink T, Medero R, Rutkowski D, Roldán-Alzate A. In vitro validation of 4D flow MRI for local pulse wave velocity estimation. *Cardiovasc Eng Technol*. 2018;9:674–687. doi: 10.1007/s13239-018-00377-z
- Hrabak-Paar M, Kircher A, Al Sayari S, Kopp S, Santini F, Schmieder RE, Kachenoura N, Yates D, Langenickel T, Bremerich J, et al. Variability of MRI aortic stiffness measurements in a multicenter clinical trial setting: intraobserver, interobserver, and Intracenter variability of pulse wave velocity and aortic strain measurement. Radiology: Cardiothorac Imaging. 2020;2:e190090. doi: 10.1148/ryct.2020190090
- Wentland AL, Wieben O, François CJ, Munoz A, Rio D, Johnson KM, Grist TM. Aortic pulse wave velocity measurements with undersampled 4D flow-sensitive MRI: comparison to 2D and algorithm determination. J Magn Reson Imaging. 2013;37:853–859. doi: 10.1002/ jmri.23877
- Guala A, Rodriguez-Palomares JF, Dux-Santoy L, Teixido-Tura G, Maldonado G, Galian L, Huguet M, Valente F, Gutierrez L, Gonzales-Alujas T, et al. Influence of aortic dilation on the regional aortic stiffness of bicuspid aortic valve assessed by 4-dimensional flow cardiac magnetic resonance. *JACC: Cardiovasc Imaging*. 2019;12:1020–1029. doi: 10.1016/j.jcmg.2018.03.017
- Ohyama Y, Ambale-Venkatesh B, Noda C, Kim JY, Tanami Y, Teixidotura G, Chugh AR, Redheuil A, Liu CY, Wu CO, et al. Aortic arch pulse wave velocity assessed by magnetic resonance imaging as a predictor of incident cardiovascular events: the MESA (Multi-Ethnic Study of Atherosclerosis). *Hypertension*. 2017;70:524–530. doi: 10.1161/HYPERTENSIONAHA.116.08749
- Maroules CD, Khera A, Ayers C, Goel A, Peshock RM, Abbara S, King KS. Cardiovascular outcome associations among cardiovascular magnetic resonance measures of arterial stiffness: the Dallas heart study. J Cardiovasc Magn Reson. 2014;16:1–9. doi: 10.1186/1532-429X-16-33
- Shahzad R, Shankar A, Amier R, Nijveldt R, Westenberg JJM, De Roos A, Lelieveldt BPF, Van Der Geest RJ. Quantification of aortic pulse wave velocity from a population based cohort: a fully automatic method. *J Cardiovasc Magn Reson*. 2019;21:1–14. doi: 10.1186/ s12968-019-0530-y
- Schulz-Menger J, Bluemke DA, Bremerich J, Flamm SD, Fogel MA, Friedrich MG, Kim RJ, von Knobelsdorff-Brenkenhoff F, Kramer CM, Pennell DJ, et al. Standardized image interpretation and post-processing in cardiovascular magnetic resonance–2020 update. *J Cardiovasc Magn Reson*. 2020;22:1–22. doi: 10.1186/s12968-020-00610-6
- Malayeri A, Natori S, Bahrami H, Bertoni AG, Kronmal R, Lima JAC, Bluemke DA. Relation of Aortic Wall thickness and distensibility to cardiovascular risk factors (from the Multi-Ethnic Study of Atherosclerosis [MESA]). Am J Cardiol. 2008;102:491–496. doi: 10.1016/j.amjcard.2008.04.010
- Rosero EB, Peshock RM, Khera A, Clagett P, Lo H, Timaran CH.
 Sex, race, and age distributions of mean aortic wall thickness in a

- multiethnic population-based sample. *J Vasc Surg.* 2011;53:950–957. doi: 10.1016/j.jvs.2010.10.073
- Belvroy VM, De Beaufort HWL, Van Herwaarden JA, Bismuth J, Moll FL, Trimarchi S. Tortuosity of the descending thoracic aorta: normal values by age. *PLoS ONE*. 2019;14:1–12. doi: 10.1371/journal. pone.0215549
- Craiem D, Chironi G, Redheuil A, Casciaro ME, Mousseaux E, Simon A, Armentano RL. Aging impact on thoracic aorta 3D morphometry in intermediate-risk subjects: looking beyond coronary arteries with non-contrast cardiac CT. Ann Biomed Eng. 2012;40:1028–1038. doi: 10.1007/s10439-011-0487-v
- Shang EK, Lai E, Pouch AM, Hinmon R, Gorman RC, Gorman JH, Sehgal CM, Ferrari G, Bavaria JE, Jackson BM. Validation of semiautomated and locally resolved aortic wall thickness measurements from computed tomography. J Vasc Surg. 2015;61:1034–1040. doi: 10.1016/j.jvs.2013.11.065
- Slobodin G, Nakhleh A, Rimar D, Wolfson V, Rosner I, Odeh M. Increased aortic wall thickness for the diagnosis of aortitis: a computed tomography-based study. *Int J Rheumatic Dis.* 2016;19:82–86. doi: 10.1111/1756-185X.12742
- Dux-Santoy L, Rodríguez-Palomares JF, Teixido-Tura G, Ruiz-Muñoz A, Casas G, Valente F, Servato ML, Galian-Gay L, Gutiérrez L, González-Alujas T, et al. Registration-based semi-automatic assessment of aortic diameter growth rate from contrast-enhanced computed tomography outperforms manual quantification. *Eur Radiol*. 2022;32:1997–2009. doi: 10.1007/s00330-021-08273-2
- Craiem D, Chironi G, Casciaro ME, Redheuil A, Mousseaux E, Simon A. Three-dimensional evaluation of thoracic aorta enlargement and unfolding in hypertensive men using non-contrast computed tomography. *J Hum Hypertens*. 2013;27:504–509. doi: 10.1038/ ihh.2012.69
- Lorbeer R, Schneider T, Quadrat A, Kühn JP, Dörr M, Völzke H, Lieb W, Hegenscheid K, Mensel B. Cardiovascular risk factors and thoracic aortic wall thickness in a general population. J Vasc Interv Radiol. 2015;26:635–641. doi: 10.1016/j.jvir.2014.12.022
- Kawel-Boehm N, Maceira A, Tee M, Eng J, Williams R, Bluemke DA, Vogel-Claussen J, Valsangiacomo-Buechel ER, Turkbey EB, Plein S. Normal values for cardiovascular magnetic resonance in adults and children. J Cardiovasc Mag Reson. 2015;17:1–33. doi: 10.1186/ s12968-015-0111-7
- Chang HW, Kim SH, Hakim AR, Chung S, Kim DJ, Lee JH, Kim JS, Lim C, Park KH. Diameter and growth rate of the thoracic aortaanalysis based on serial computed tomography scans. *J Thorac Dis*. 2020;12:4002–4013. doi: 10.21037/jtd-20-1275
- Rogers IS, Massaro JM, Truong QA, Mahabadi A, Kriegel MF, Fox CS, Thanassoulis G, Isselbacher EM, Hoffmann U, O'Donnell CJ. Distribution, determinants, and normal reference values of thoracic and abdominal aortic diameters by computed tomography (from the Framingham Heart Study). Am J Cardiol. 2013;111:1510–1516. doi: 10.1016/j.amjcard.2013.01.306
- 47. Kälsch H, Lehmann N, Möhlenkamp S, Becker A, Moebus S, Schmermund A, Stang A, Mahabadi AA, Mann K, Jöckel K-H, et al. Body-surface adjusted aortic reference diameters for improved identification of patients with thoracic aortic aneurysms: results from the population-based Heinz Nixdorf Recall study. *Int J Cardiol*. 2013;163:72–78. doi: 10.1016/j.ijcard.2011.05.039
- Kawel-Boehm N, Hetzel SJ, Ambale-Venkatesh B, Captur G, Francois CJ, Jerosch-Herold M, Salerno M, Teague SD, Valsangiacomo-Buechel E, van der Geest RJ, et al. Reference ranges ("normal values") for cardiovascular magnetic resonance (CMR) in adults and children: 2020 update. *J Cardiovasc Magn Reson*. 2020;22:87. doi: 10.1186/ s12968-020-00683-3
- Sugawara J, Hayashi K, Yokoi T, Tanaka H. Age-associated elongation of the ascending aorta in adults. *J Am Coll Cardiol Imaging*. 2008;1:739–748. doi: 10.1016/j.jcmg.2008.06.010
- Morrison TM, Choi G, Zarins CK, Taylor CA. Circumferential and longitudinal cyclic strain of the human thoracic aorta: age-related changes. *J Vasc Surg.* 2009;49:1029–1036. doi: 10.1016/j.jvs.2008.11.056
- Tawfik AM, Sobh DM, Gadelhak B, Sobh HM, Batouty NM. The effect of age and gender on tortuosity of the descending thoracic aorta. *Eur J Radiol*. 2019;110:54–59. doi: 10.1016/j.ejrad.2018.11.017
- Rylski B, Desjardins B, Moser W, Bavaria JE, Milewski RK. Genderrelated changes in aortic geometry throughout life. Eur J Cardio-Thorac Surg. 2014;45:805–811. doi: 10.1093/ejcts/ezt597

- Potthast S, Mitsumori L, Stanescu LA, Richardson ML, Branch K, Dubinsky TJ, Maki JH. Measuring aortic diameter with different MR techniques: comparison of three-dimensional (3D) navigated steady-state free-precession (SSFP), 3D contrast-enhanced magnetic resonance angiography (CE-MRA), 2D T2 black blood, and 2D cine SSFP. J Magn Reson Imaging. 2010;31:177–184. doi: 10.1002/ imri.22016
- Heuts S, Adriaans BP, Rylski B, Mihl C, Bekkers SCAM, Olsthoorn JR, Natour E, Bouman H, Berezowski M, Kosiorowska K, et al. Evaluating the diagnostic accuracy of maximal aortic diameter, length and volume for prediction of aortic dissection. *Heart*. 2020;1–6:892–897. doi: 10.1136/heartjnl-2019-316251
- Lu TLC, Rizzo E, Marques-Vidal PM, Von Segesser LK, Dehmeshki J, Qanadli SD. Variability of ascending aorta diameter measurements as assessed with electrocardiography-gated multidetector computerized tomography and computer assisted diagnosis software. *Interact Cardiovasc Thorac Surg.* 2010;10:217–221. doi: 10.1510/ iovts.2009.216275
- Qazi S, Massaro JM, Chuang ML, D'Agostino RB, Hoffmann U, O'Donnell CJ. Increased aortic diameters on multidetector computed tomographic scan are independent predictors of incident adverse cardiovascular events: the Framingham Heart Study. Circulation: Cardiovasc Imaging. 2017;10:e006776. doi: 10.1161/ CIRCIMAGING.117.006776
- Norman P, Le M, Pearce C, Jamrozik K. Infrarenal aortic diameter predicts all-cause mortality. *Arterioscler Thromb Vasc Biol*. 2004;24:1278–1282. doi: 10.1161/01.ATV.0000131261.12051.7f
- Duncan JL, Harrild KA, Iversen L, Lee AJ, Godden DJ. Long term outcomes in men screened for abdominal aortic aneurysm: prospective cohort study. BMJ. 2012;344:e2958. doi: 10.1136/bmj.e2958
- Sun L, Li J, Wang L, Li Q, He H, Li X, Li M, Wang T, Zhao C, Zhang X, et al. Aortic geometric alteration associated with acute type B aortic dissection: angulation, tortuosity, and arch type. Front Physiol. 2021;12:1–9. doi: 10.3389/fphys.2021.708651
- Zha Y, Peng G, Li L, Yang C, Lu X, Peng Z. Quantitative aortic distensibility measurement using CT in patients with abdominal aortic aneurysm: reproducibility and clinical relevance. *BioMed Res Int.* 2017;2017:5436927. doi: 10.1155/2017/5436927
- Ganten M, Krautter U, Hosch W, Hansmann J, von Tengg-Kobligk H, Delorme S, Kauczor HU, Kauffmann GW, Bock M. Age related changes of human aortic distensibility: evaluation with ECG-gated CT. Eur Radiol. 2007;17:701–708. doi: 10.1007/s00330-006-0309-z
- Guala A, Tosello F, Leone D, Sabia L, D'Ascenzo F, Moretti C, Bollati M, Veglio F, Ridolfi L, Milan A. Multiscale mathematical modeling vs. the generalized transfer function approach for aortic pressure estimation: a comparison with invasive data. *Hypertens Res.* 2019;42:690–698. doi: 10.1038/s41440-018-0159-5
- Bell V, Mitchell WA, Sigurösson S, Westenberg JJM, Gotal JD, Torjesen AA, Aspelund T, Launer LJ, De Roos A, Gudnason V, et al. Longitudinal and circumferential strain of the proximal aorta. *J Am Heart Assoc*, 2014;3:e001536. doi: 10.1161/JAHA.114.001536
- Herment A, Lefort M, Kachenoura N, De Cesare A, Taviani V, Graves MJ, Pellot-Barakat C, Frouin F, Mousseaux E. Automated estimation of aortic strain from steady-state free-precession and phase contrast MR images. *Magn Reson Med*. 2011;65:986–993. doi: 10.1002/ mm. 22678
- Rose JL, Lalande A, Bouchot O, Bourennane EB, Walker PM, Ugolini P, Revol-Muller C, Cartier R, Brunotte F. Influence of age and sex on aortic distensibility assessed by MRI in healthy subjects. *Magn Reson Imaging*. 2010;28:255–263. doi: 10.1016/j.mri.2009.07.001
- Nelson AJ, Worthley SG, Cameron JD, Willoughby SR, Piantadosi C, Carbone A, Dundon BK, Leung MC, Hope SA, Meredith IT, et al. Cardiovascular magnetic resonance-derived aortic distensibility: validation and observed regional differences in the elderly. *J Hypertens*. 2009;27:535–542. doi: 10.1097/HJH.0b013e32831e4599
- Nethononda RM, Lewandowski AJ, Stewart R, Kylinterias I, Whitworth P, Francis J, Leeson P, Watkins H, Neubauer S, Rider OJ. Gender specific patterns of age-related decline in aortic stiffness: a cardiovascular magnetic resonance study including normal ranges. *J Cardiovasc Magn Reson*. 2015;17:1–9. doi: 10.1186/s12968-015-0126-0
- Martin C, Sun W, Primiano C, McKay R, Elefteriades JA. Agedependent ascending aorta mechanics assessed through multiphase CT. Ann Biomed Eng. 2013;41:2565–2574. doi: 10.1007/ s10439-013-0856-9

- Redheuil A, Wu CO, Kachenoura N, Ohyama Y, Yan RT, Bertoni AG, Hundley WG, Duprez D, Jacobs DR, Daniels LB, et al. Proximal aortic distensibility is an independent predictor of all- cause mortality and incident cardiovascular events: the MESA study. *J Am Coll Cardiol*. 2014;64:2619–2629. doi: 10.1016/j.jacc.2014.09.060
- Tosello F, Guala A, D'ascenzo F, Bollati M, Leone D, Sabia L, Bruno G, Mingrone G, Astarita A, Vallelonga F, et al. Central pulse pressure is inversely associated with proximal aortic remodelling. *J Hypertens*. 2021;39:919–925. doi: 10.1097/HJH.0000000000002730
- Bos D, Leening MJG, Kavousi M, Hofman A, Franco OH, Van Der Lugt A, Vernooij MW, Ikram MA. Comparison of atherosclerotic calcification in major vessel beds on the risk of all-cause and cause-specific mortality: the Rotterdam study. Circulation: Cardiovasc Imaging. 2015;8:1–9.
- Wong ND, Gransar H, Shaw L, Polk D, Moon JH, Miranda-Peats R, Hayes SW, Thomson LEJ, Rozanski A, Friedman JD, et al. Thoracic aortic calcium versus coronary artery calcium for the prediction of coronary heart disease and cardiovascular disease events. *JACC:* Cardiovasc Imaging. 2009;2:319–326. doi: 10.1016/j.jcmg.2008.12.010
- Jurgens PT, Carr JJ, Terry JG, Rana JS, Jacobs DR, Duprez DA. Association of Abdominal Aorta Calcium and Coronary Artery Calcium with incident cardiovascular and coronary heart disease events in Black and White middle-aged people: the Coronary Artery Risk Development in Young Adults study. J Am Heart Assoc. 2021;10:e023037. doi: 10.1161/JAHA.121.023037
- Craiem D, Chironi G, Casciaro ME, Graf S, Simon A. Calcifications of the thoracic aorta on extended non-contrast-enhanced cardiac CT. PLoS ONE. 2014;9:e109584. doi: 10.1371/journal.pone.0109584
- Hoffmann U, Massaro JM, D'Agostino RB, Kathiresan S, Fox CS, O'Donnell CJ. Cardiovascular event prediction and risk reclassification by coronary, aortic, and valvular calcification in the Framingham Heart Study. J Am Heart Assoc. 2016;5:1–11. doi: 10.1161/ JIAHA 115.003144
- Hecht H, Blaha MJ, Berman DS, Nasir K, Budoff M, Leipsic J, Blankstein R, Narula J, Rumberger J, Shaw LJ. Clinical indications for coronary artery calcium scoring in asymptomatic patients: expert consensus statement from the Society of Cardiovascular Computed Tomography. J Cardiovasc Comput Tomogr. 2017;11:157–168. doi: 10.1016/j.jcct.2017.02.010
- Janjua SA, Massaro JM, Chuang ML, D'Agostino RB, Hoffmann U, O'Donnell CJ. Thresholds for abdominal aortic calcium that predict cardiovascular disease events in the Framingham Heart Study. JACC: Cardiovasc Imaging. 2021;14:695–697. doi: 10.1016/j. jcmg.2020.09.019
- Neves PO, Andrade J, Monção H. Coronary artery calcium score: current status. *Radiol Bras*. 2017;50:182–189. doi: 10.1590/0100-3984.2015.0235
- Fernández-Friera L, Peñalvo JL, Fernández-Ortiz A, Ibañez B, López-Melgar B, Laclaustra M, Oliva B, Mocoroa A, Mendiguren J, De Vega VM, et al. Prevalence, vascular distribution, and multiterritorial extent of subclinical atherosclerosis in a middle-aged cohort the PESA (Progression of Early Subclinical Atherosclerosis) study. *Circulation*. 2015;131:2104–2113. doi: 10.1161/ CIRCULATIONAHA.114.014310
- Kavousi M, Desai CS, Ayers C, Blumenthal RS, Budoff MJ, Mahabadi AA, Ikram MA, Van Der Lugt A, Hofman A, Erbel R, et al. Prevalence and prognostic implications of coronary artery calcification in low-risk women: a meta-analysis. *JAMA*. 2016;316:2126–2134. doi: 10.1001/jama.2016.17020
- Villines TC, Taylor AJ. Multi-Ethnic Study of Atherosclerosis arterial age versus Framingham 10-year or lifetime cardiovascular risk. Am J Cardiol. 2012;110:1627–1630. doi: 10.1016/j.amjcard.2012.07.018
- Yamamoto H, Budoff MJ, Lu B, Takasu J, Oudiz RJ, Mao S. Reproducibility of three different scoring systems for measurement of coronary calcium. *Int J Cardiovasc Imaging*. 2002;18:391–397. doi: 10.1023/A:1016051606758
- Alluri K, Joshi PH, Henry TS, Blumenthal RS, Nasir K, Blaha MJ. Scoring of coronary artery calcium scans: history, assumptions, current limitations, and future directions. *Atherosclerosis*. 2015;239:109–117. doi: 10.1016/j.atherosclerosis.2014.12.040
- 84. Choi KS, Lee W, Jung JH, Park E-A. Reproducibility of calcium scoring of the coronary arteries: comparison between different vendors and iterative reconstructions. *Acta Radiologica Open.* 2020;9:205846012092214. doi: 10.1177/2058460120922147

- Kelkar AA, Schultz WM, Khosa F, Schulman-Marcus J, O'Hartaigh BWJ, Gransar H, Blaha MJ, Knapper JT, Berman DS, Quyyumi A, et al. Long-term prognosis after coronary artery calcium scoring among low-intermediate risk women and men. *Circulation: Cardiovasc Imaging*. 2016;9:e003742. doi: 10.1161/CIRCIMAGING.115.003742
- Greenland P, Blaha MJ, Budoff MJ, Erbel R, Watson KE. Coronary calcium score and cardiovascular risk. J Am Coll Cardiol. 2018;72:434–447. doi: 10.1016/j.jacc.2018.05.027
- Blaha MJ, Cainzos-Achirica M, Greenland P, McEvoy JW, Blankstein R, Budoff MJ, Dardari Z, Sibley CT, Burke GL, Kronmal RA, et al. Role of coronary artery calcium score of zero and other negative risk markers for cardiovascular disease: the Multi-Ethnic Study of Atherosclerosis (MESA). Circulation. 2016;133:849–858. doi: 10.1161/ CIRCUI. ATIONAHA.115.018524
- Wilson PWF, Kauppila LI, O'Donnell CJ, Kiel DP, Hannan M, Polak JM, Cupples LA. Abdominal aortic calcific deposits are an important predictor of vascular morbidity and mortality. Circulation. 2001;103:1529– 1534. doi: 10.1161/01.CIR.103.11.1529
- Fernández-Friera L, Fuster V, López-Melgar B, Oliva B, Sánchez-González J, Macías A, Pérez-Asenjo B, Zamudio D, Alonso-Farto JC, España S, et al. Vascular inflammation in subclinical atherosclerosis detected by hybrid PET/MRI. *J Am Coll Cardiol*. 2019;73:1371–1382. doi: 10.1016/j.jacc.2018.12.075
- Pasha AK, Moghbel M, Saboury B, Gharavi MH, Blomberg BA, Torigian DA, Kwee TC, Basu S, Mohler ER, Alavi A. Effects of age and cardiovascular risk factors on 18F-FDG PET/CT quantification of atherosclerosis in the aorta and peripheral arteries. *Hell J Nucl Med*. 2015;18:5–10. doi: 10.1967/s002449910161
- Figueroa AL, Abdelbaky A, Truong QA, Corsini E, MacNabb MH, Lavender ZR, Lawler MA, Grinspoon SK, Brady TJ, Nasir K, et al. Measurement of arterial activity on routine FDG PET/CT images improves prediction of risk of future CV events. *JACC: Cardiovasc Imaging*. 2013;6:1250–1259. doi: 10.1016/j.jcmg.2013.08.006
- Vlachopoulos C, Koutagiar I, Skoumas I, Terentes-Printzios D, Zacharis E, Kolovou G, Stamatelopoulos K, Rallidis L, Katsiki N, Bilianou H, et al. Long-term administration of proprotein convertase subtilisin/ kexin type 9 inhibitors reduces arterial FDG uptake. *JACC: Cardiovasc Imaging*. 2019;12:2573–2574. doi: 10.1016/j.jcmg.2019.09.024

- van der Valk FM, Verweij SL, Zwinderman KAH, Strang AC, Kaiser Y, Marquering HA, Nederveen AJ, Stroes ESG, Verberne HJ, Rudd JHF. Thresholds for Arterial Wall inflammation quantified by 18F-FDG PET imaging: implications for vascular interventional studies. JACC: Cardiovasc Imaging. 2016;9:1198–1207. doi: 10.1016/j. icma.2016.04.007
- Craiem D, Casciaro ME, Graf S, Chironi G, Simon A, Armentano RL. Effects of aging on thoracic aorta size and shape: a non-contrast CT study. *Annu Int Conf Eng Med Biol Soc.* 2012;2012;4986–4989.
- Chuang ML, Gona PN, Qazi S, Musgrave RM, Fox CS, Massaro JM, Hoffmann U, O'Donnell CJ. Aortic arch width and cardiovascular disease in men and women in the community. J Am Heart Assoc. 2018;7:e008057. doi: 10.1161/JAHA.117.008057
- Guala A, Dux-Santoy L, Teixidó-Tura G, Ruiz-Muñoz A, Galian-Gay L, Servato ML, Valente F, Gutierrez L, Gonzalez-Alujas T, Johnson KM, et al. Wall shear stress predicts aortic dilation in patients with bicuspid aortic valve. *JACC: Cardiovasc Imaging*. 2022;15:46–56. doi: 10.1016/j.jcmg.2021.09.023
- Guzzardi DG, Barker AJ, Van Ooij P, Malaisrie C, Puthumana JJ, Belke DD, Mewhort HEM, Svystonyuk DA, Kang S, Verma S, et al. Valverelated hemodynamics mediate human bicuspid aortopathy: insights from wall shear stress mapping. *J Am Coll Cardiol*. 2015;66:892–900. doi: 10.1016/j.jacc.2015.06.1310
- Fletcher AJ, Lembo M, Kwiecinski J, Syed MBJ, Nash J, Tzolos E, Bing R, Cadet S, MacNaught G, van Beek EJR, et al. Quantifying microcalcification activity in the thoracic aorta. *J Nucl Cardiol*. 2022;29:1372– 1385. doi: 10.1007/s12350-020-02458-w
- Garrido-Oliver J, Aviles J, Córdova MM, Dux-Santoy L, Ruiz-Muñoz A, Teixido-Tura G, Maso Talou GD, Morales Ferez X, Jiménez G, Evangelista A, et al. Machine learning for the automatic assessment of aortic rotational flow and wall shear stress from 4D flow cardiac magnetic resonance imaging. *Eur Radiol*. 2022;32:7117–7127. doi: 10.1007/ s00330-022-09068-9
- 100. Pradella M, Weikert T, Sperl JI, Kärgel R, Cyriac J, Achermann R, Sauter AW, Bremerich J, Stieltjes B, Brantner P, et al. Fully automated guideline-compliant diameter measurements of the thoracic aorta on ECG-gated CT angiography using deep learning. Quant Imaging Med Surg. 2021;11:4245–4257. doi: 10.21037/qims-21-142